

FIG. 1

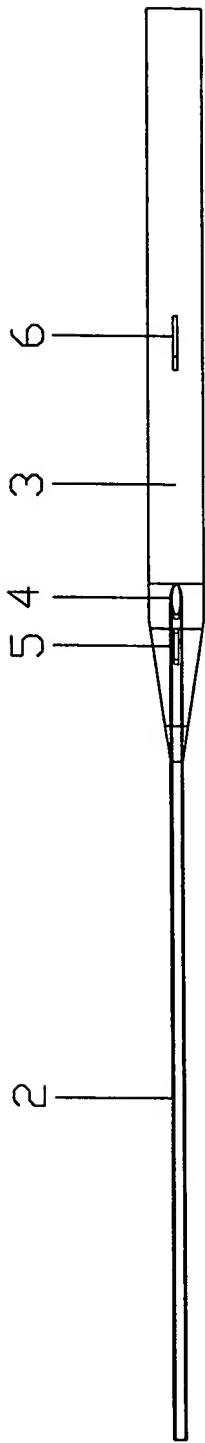

FIG. 2

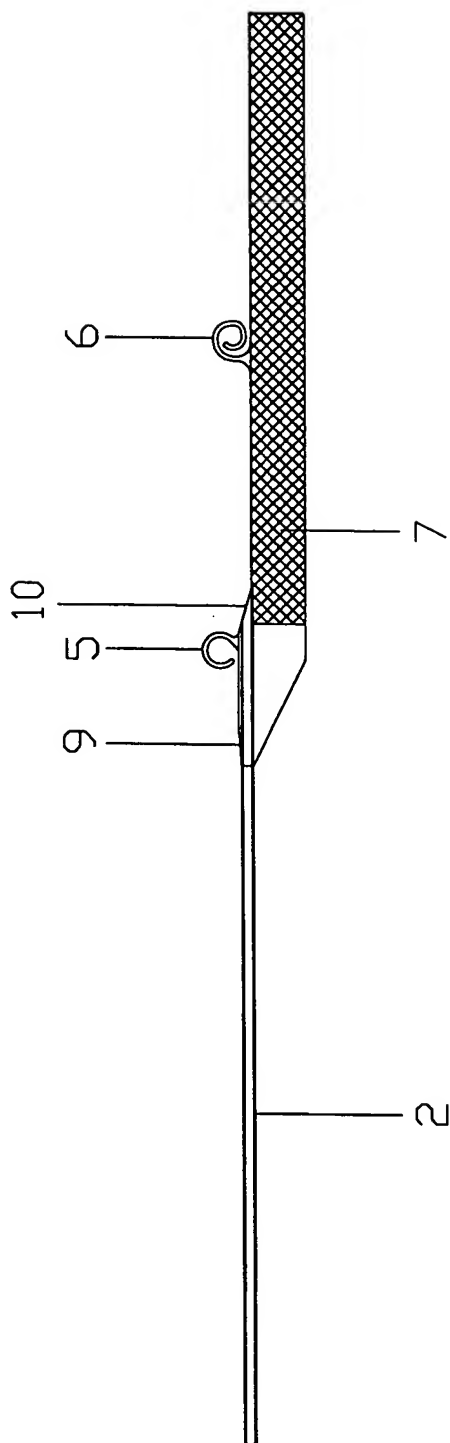

FIG. 3



FIG. 4

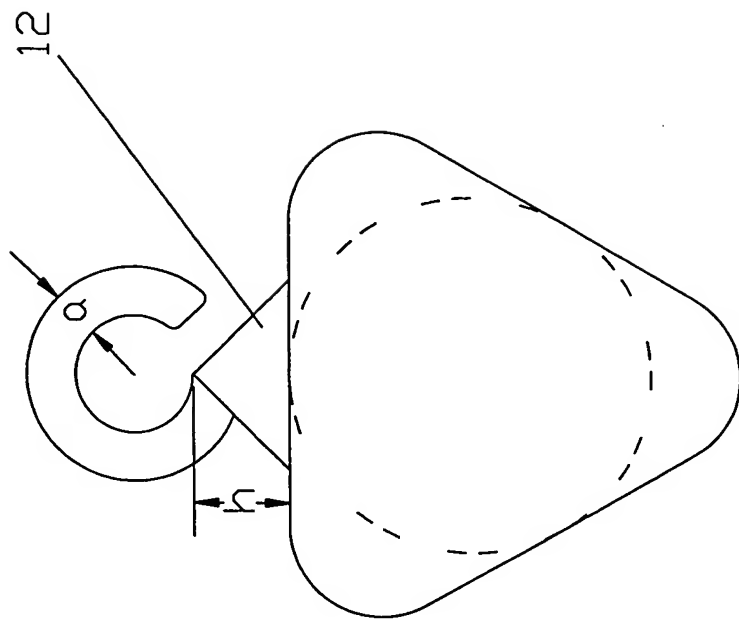

FIG. 5

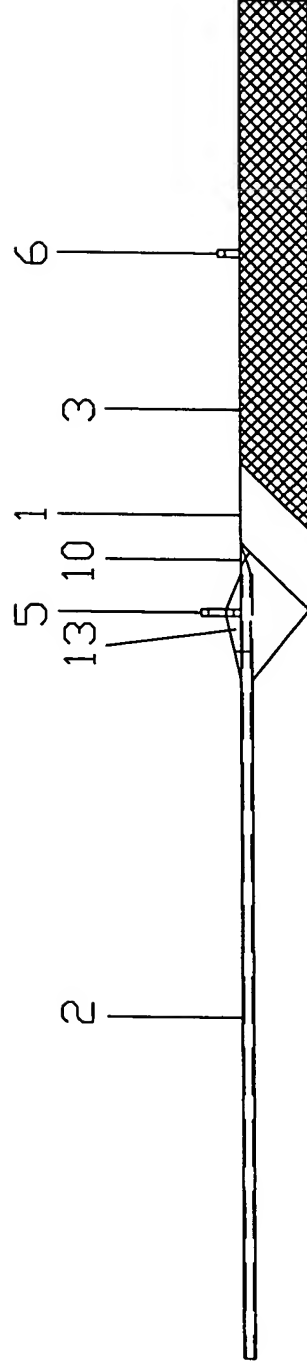

FIG. 6

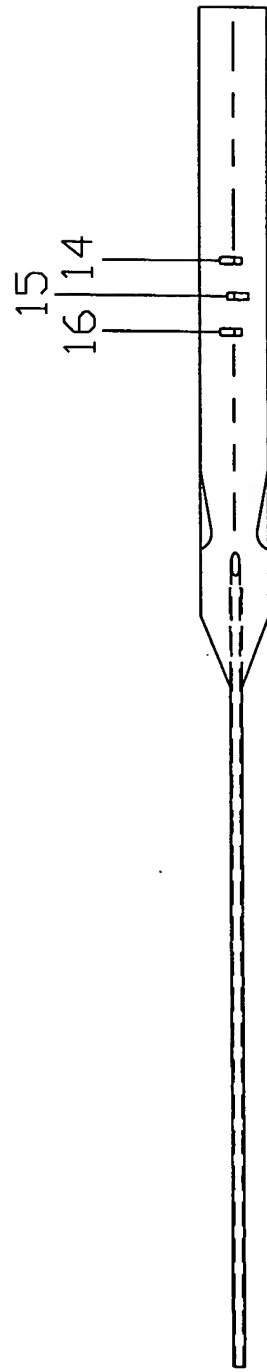

FIG. 7B

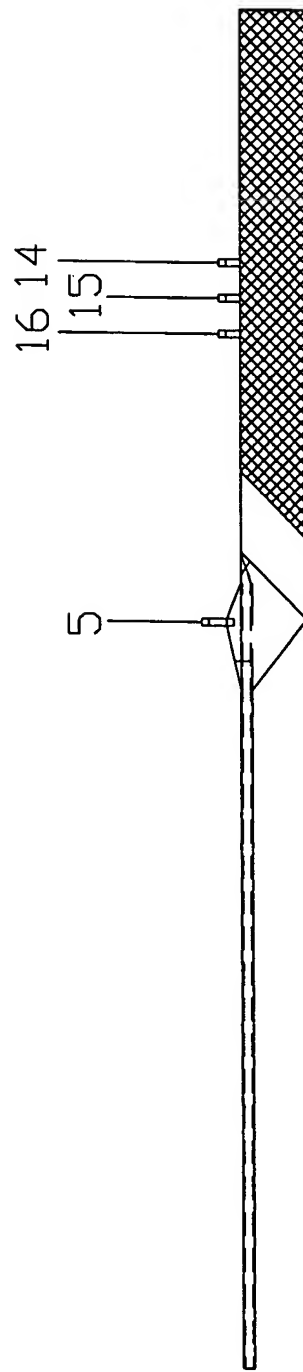

FIG. 7A

SPINAL NEEDLE

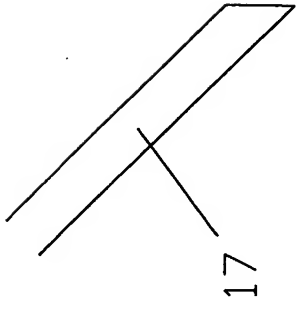

FIG. 8A

EPIDURAL NEEDLE

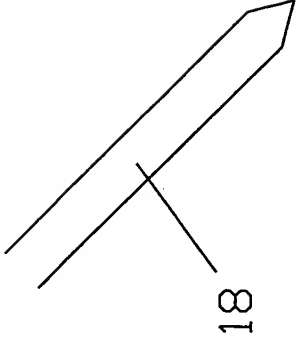

FIG. 8B

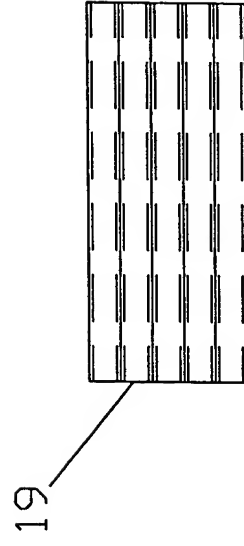

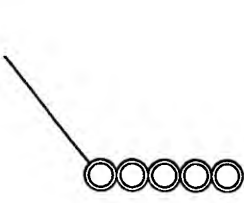

FIG. 9

FIG. 10

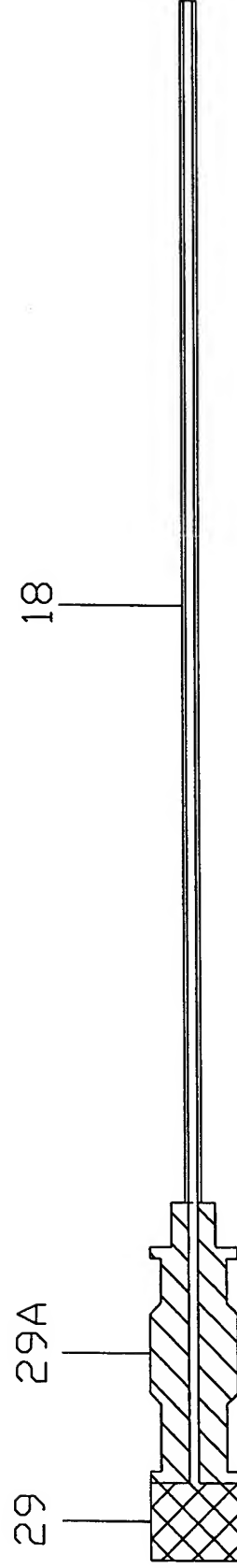

FIG. 11

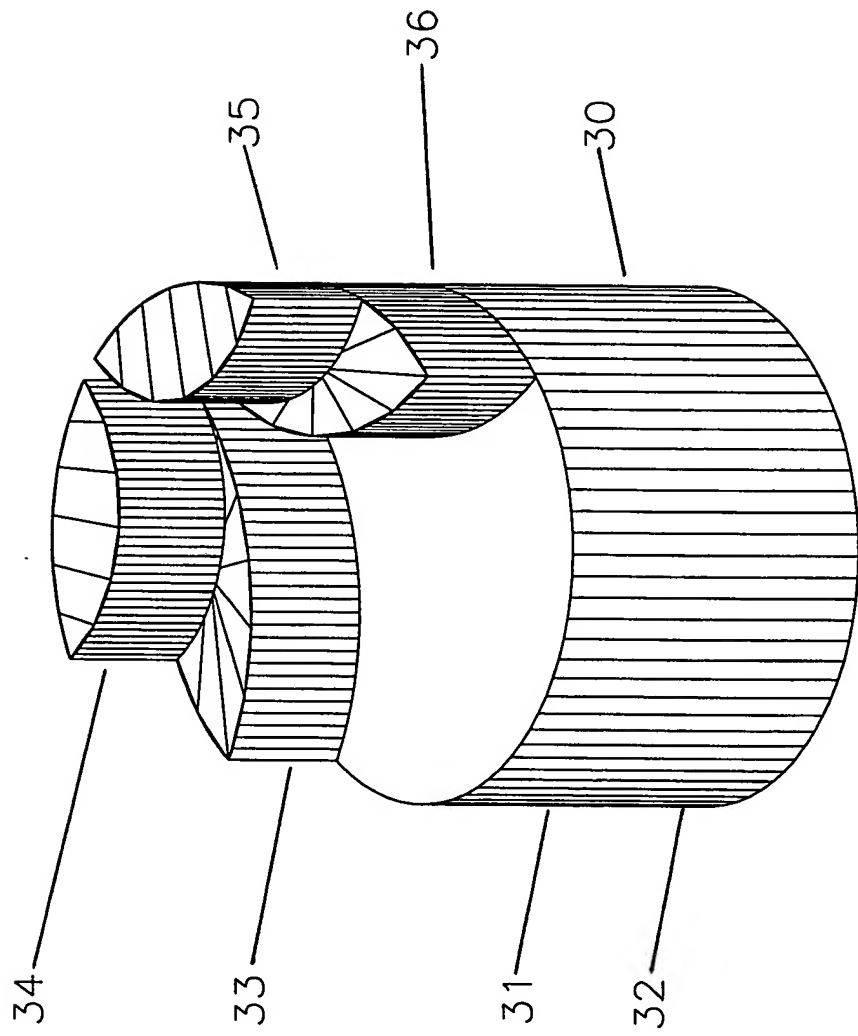

FIG. 12



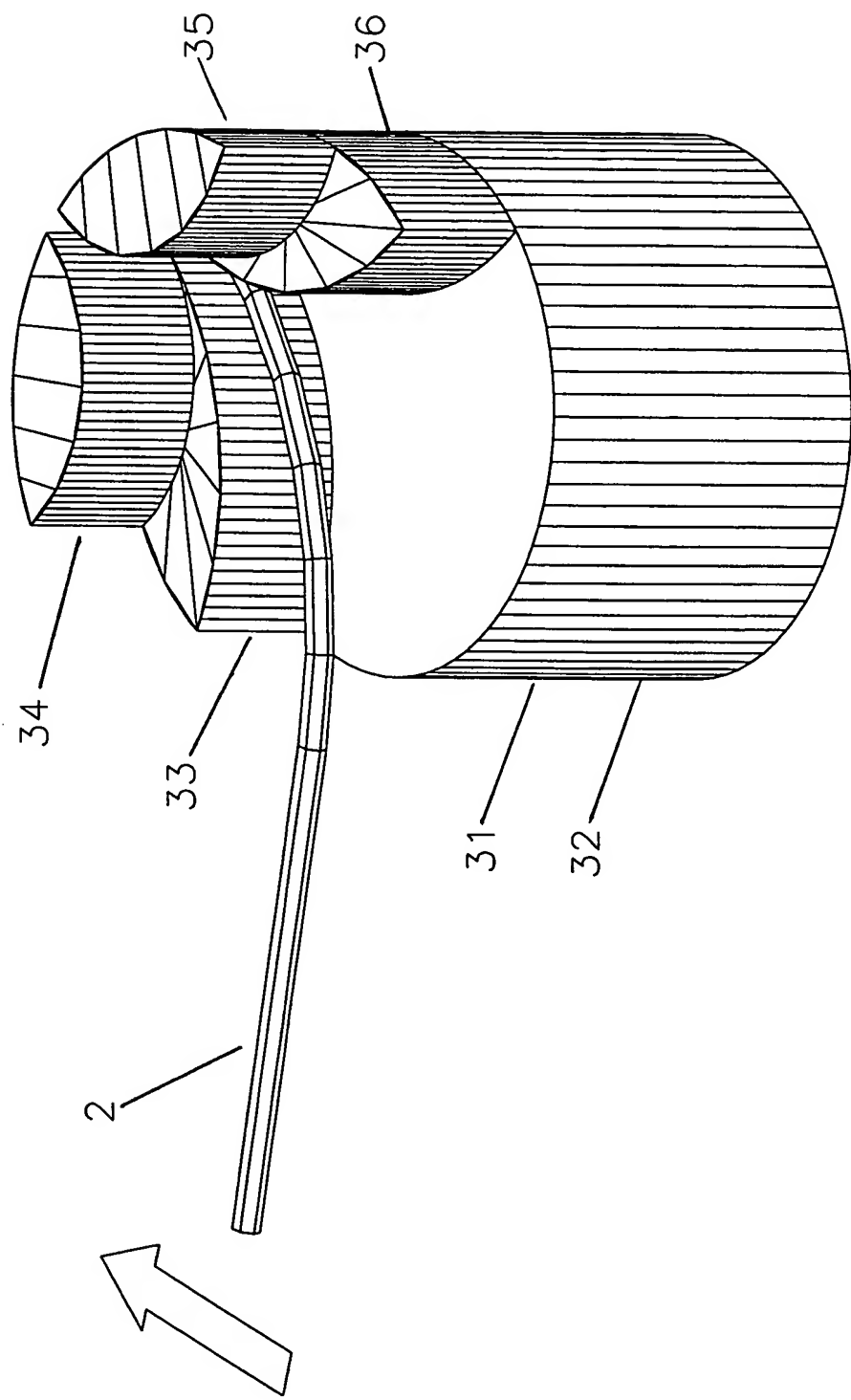

FIG. 13



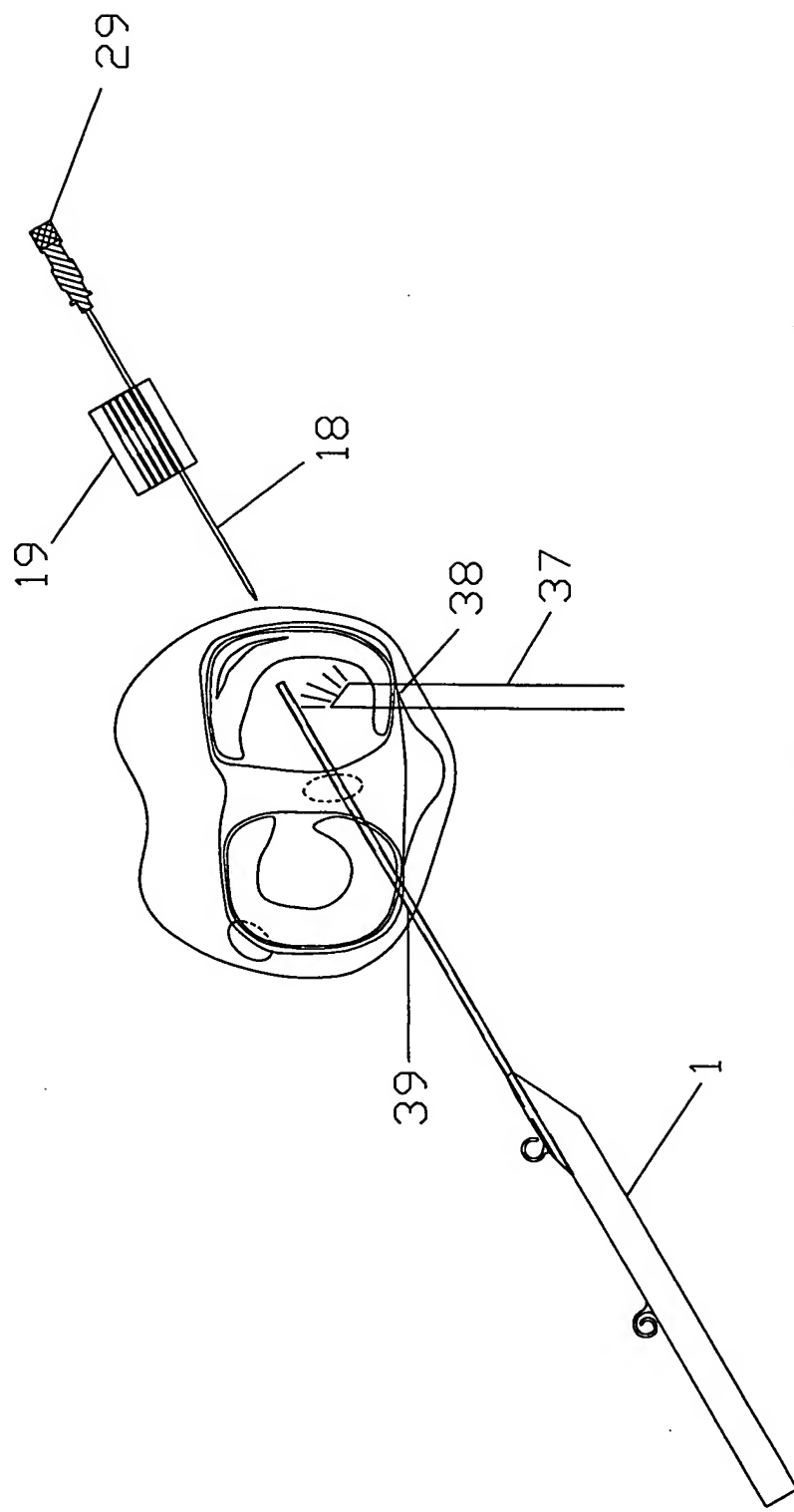

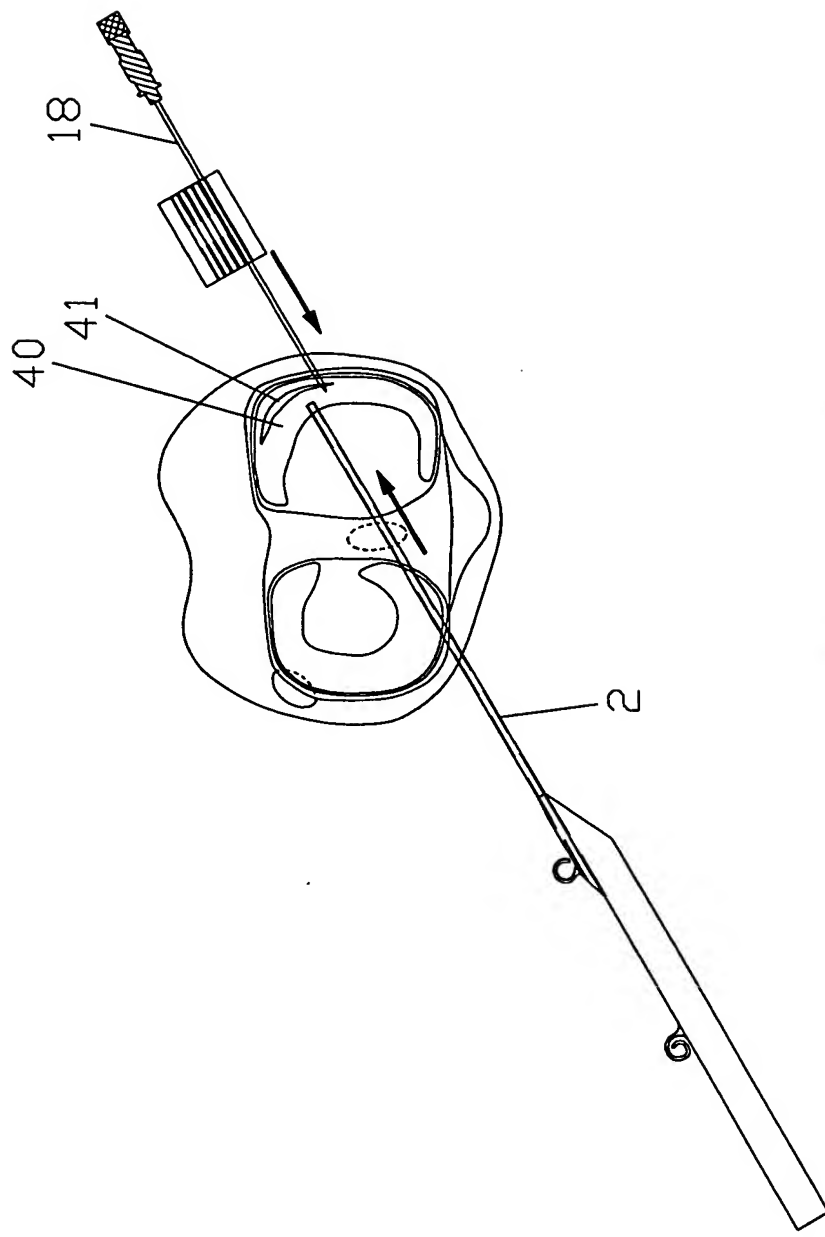

FIG. 15

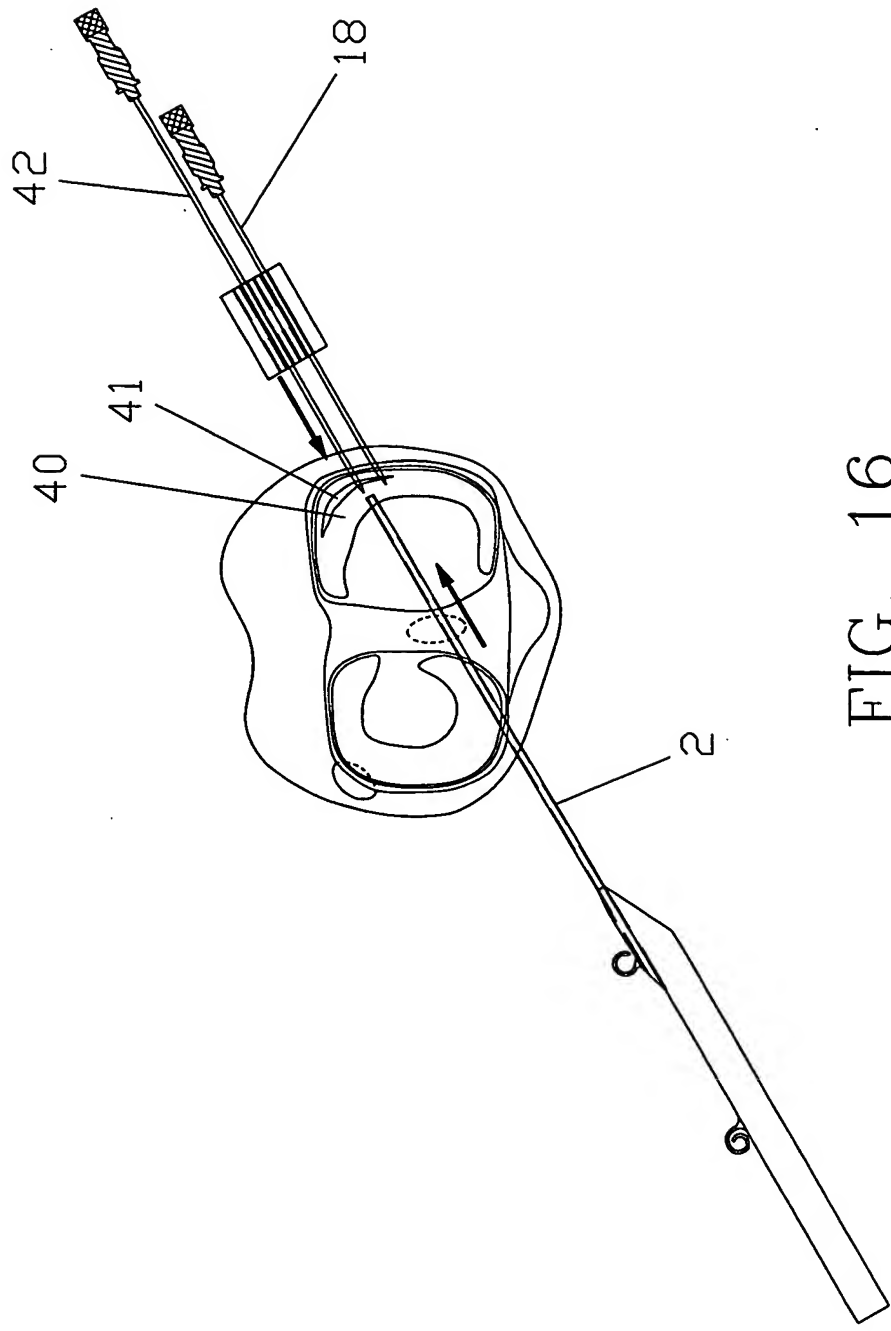

FIG. 16

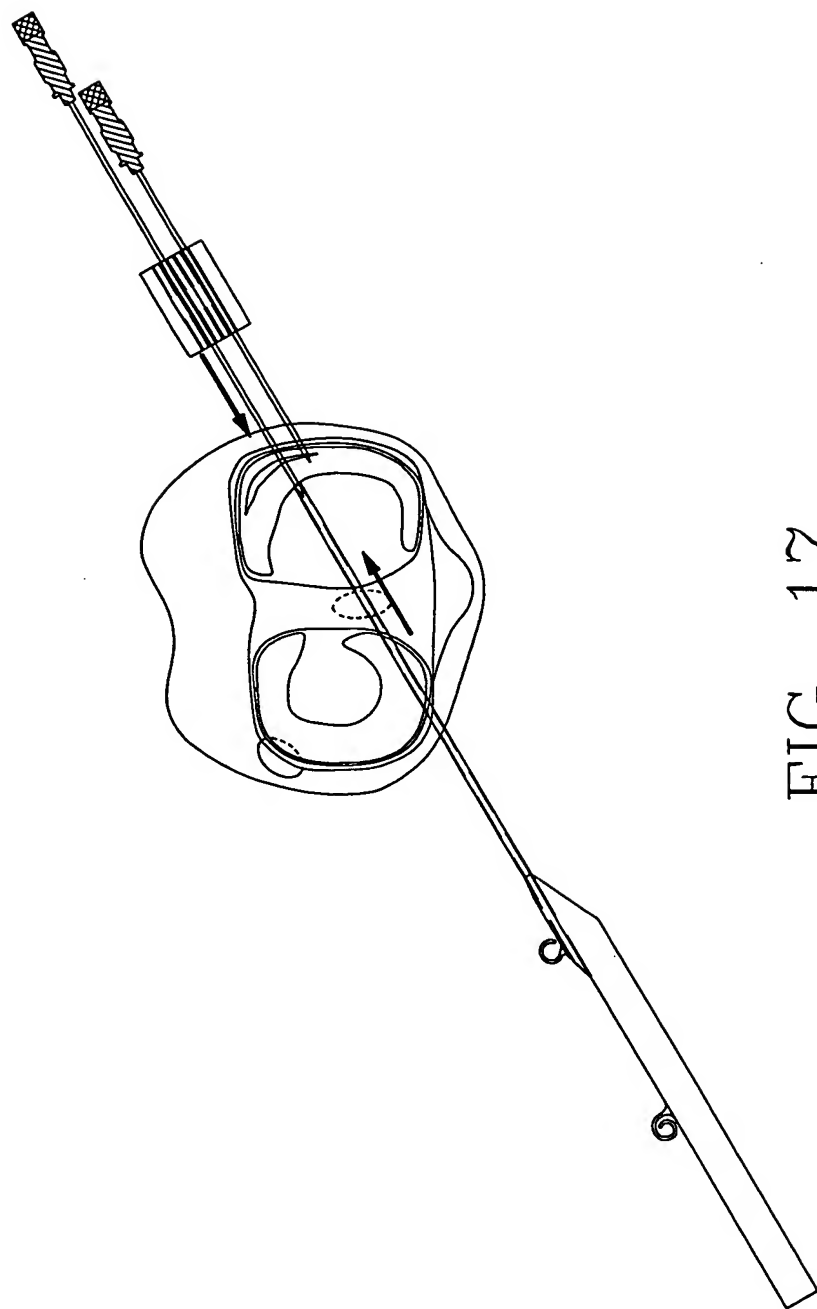

FIG. 17

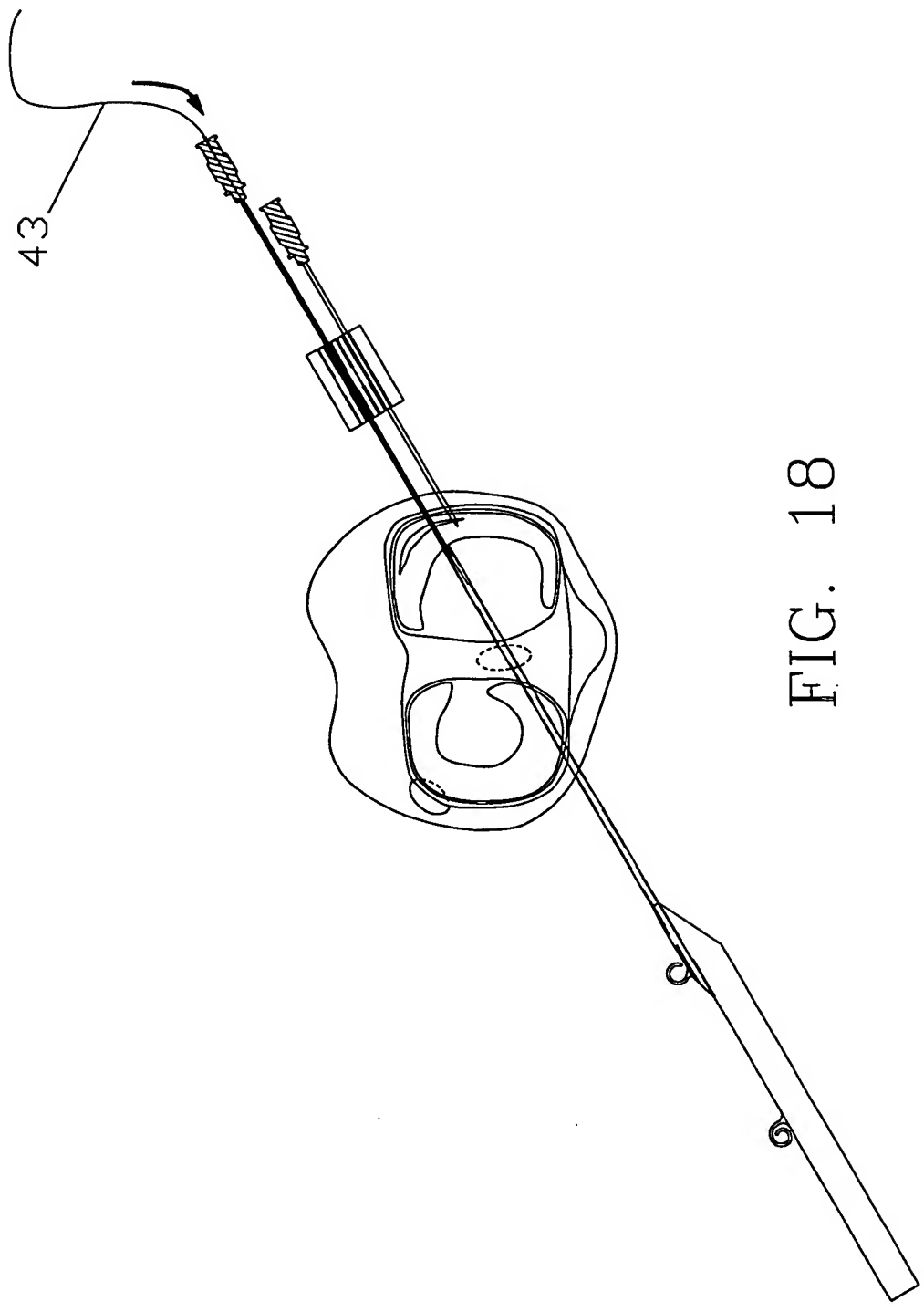

FIG. 18

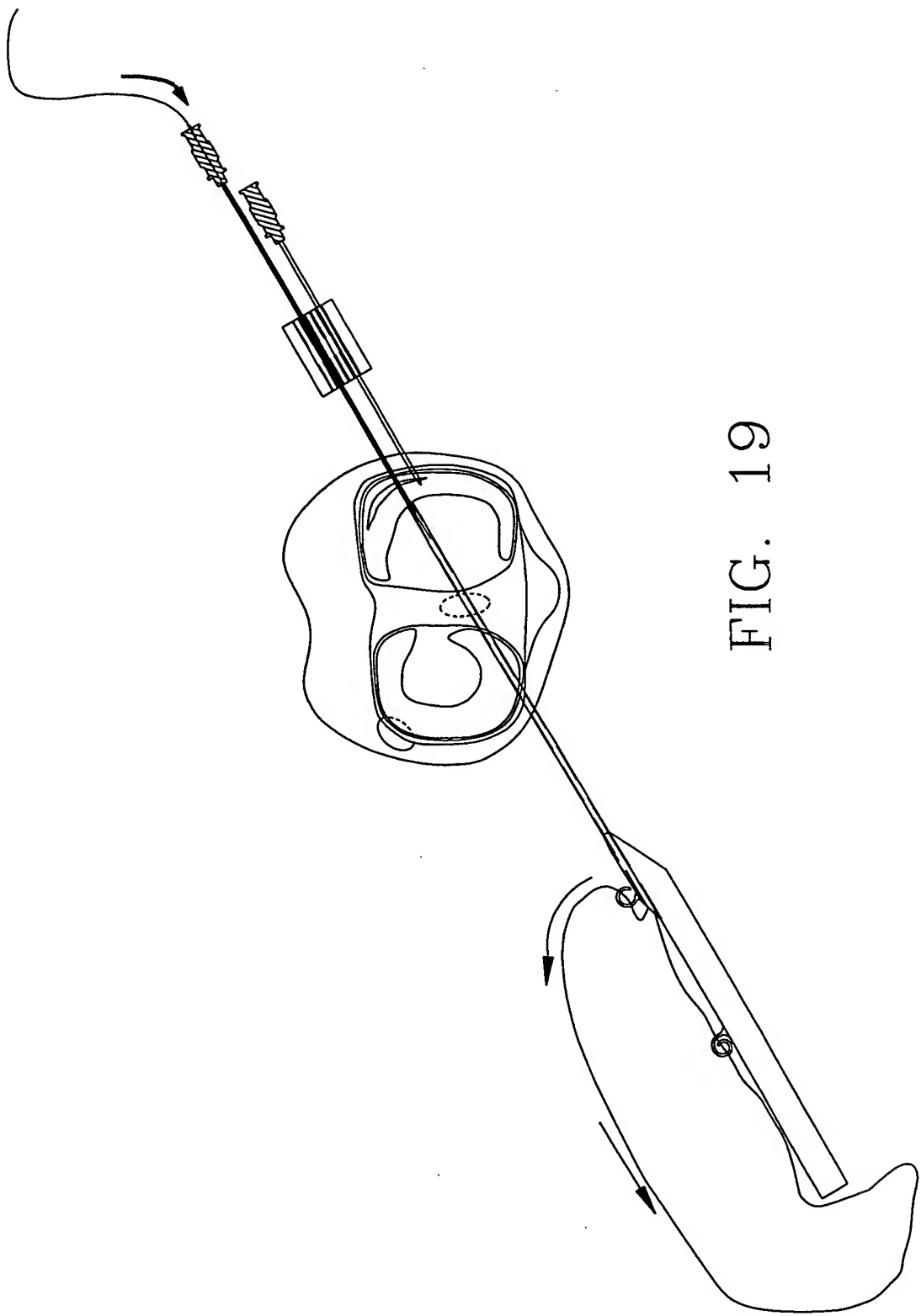

FIG. 19

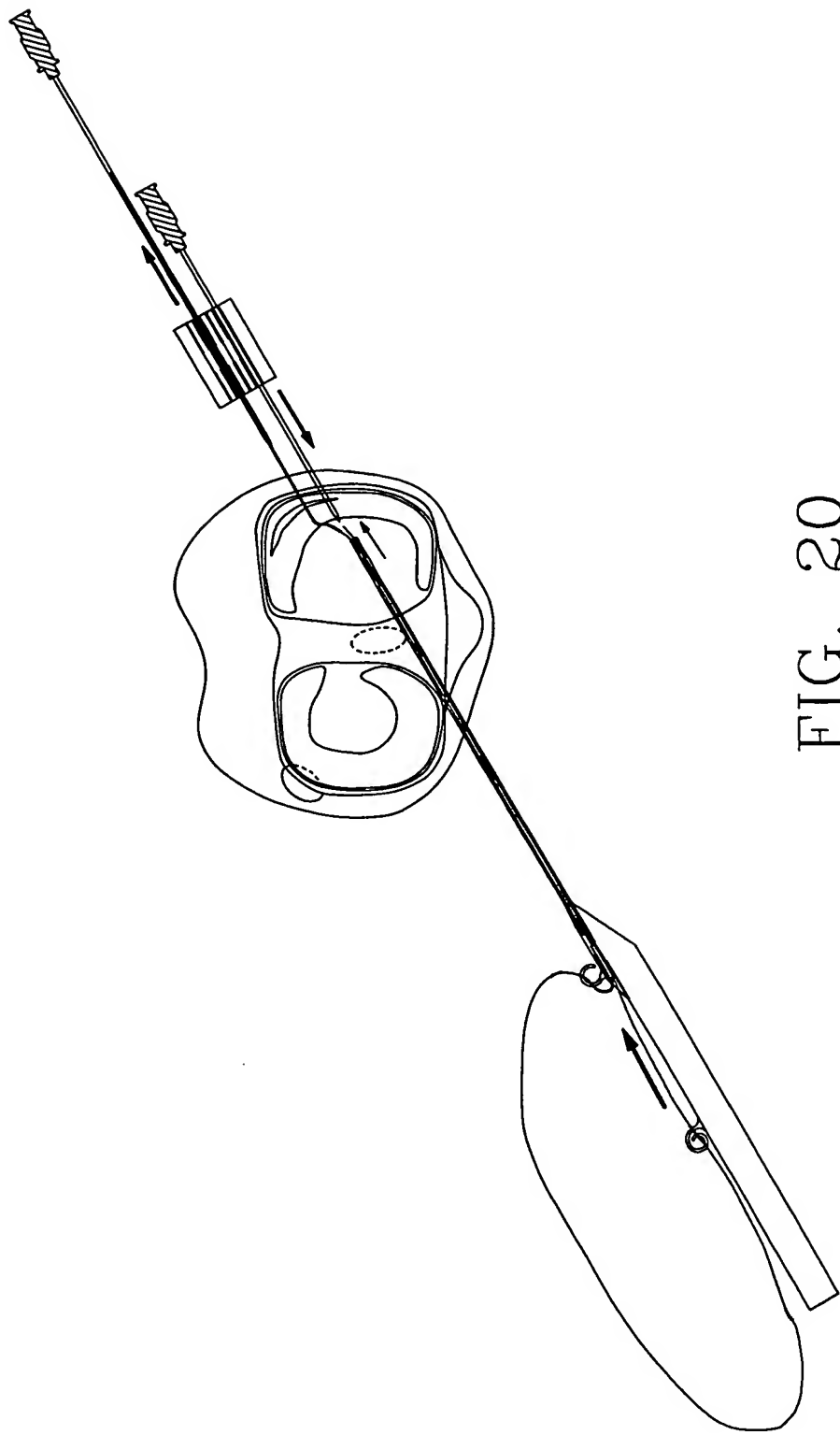

FIG. 20



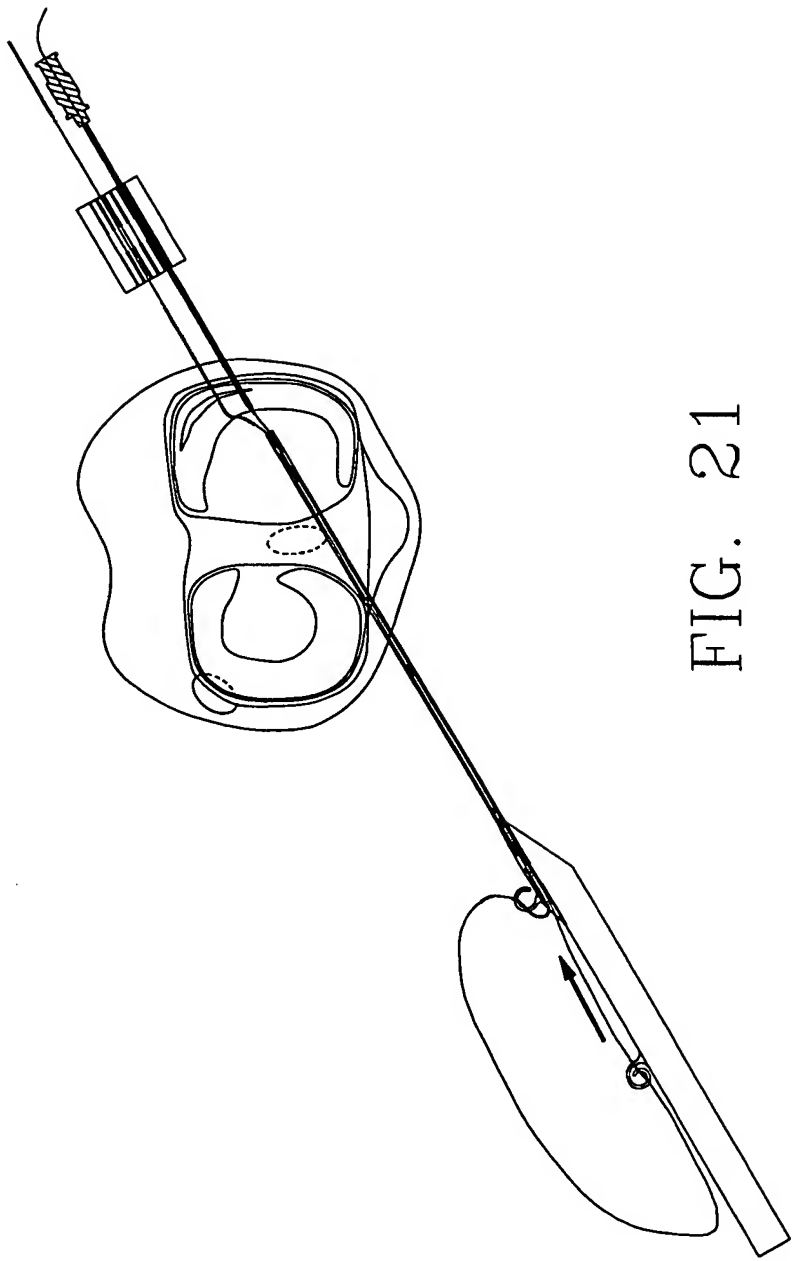

FIG. 21

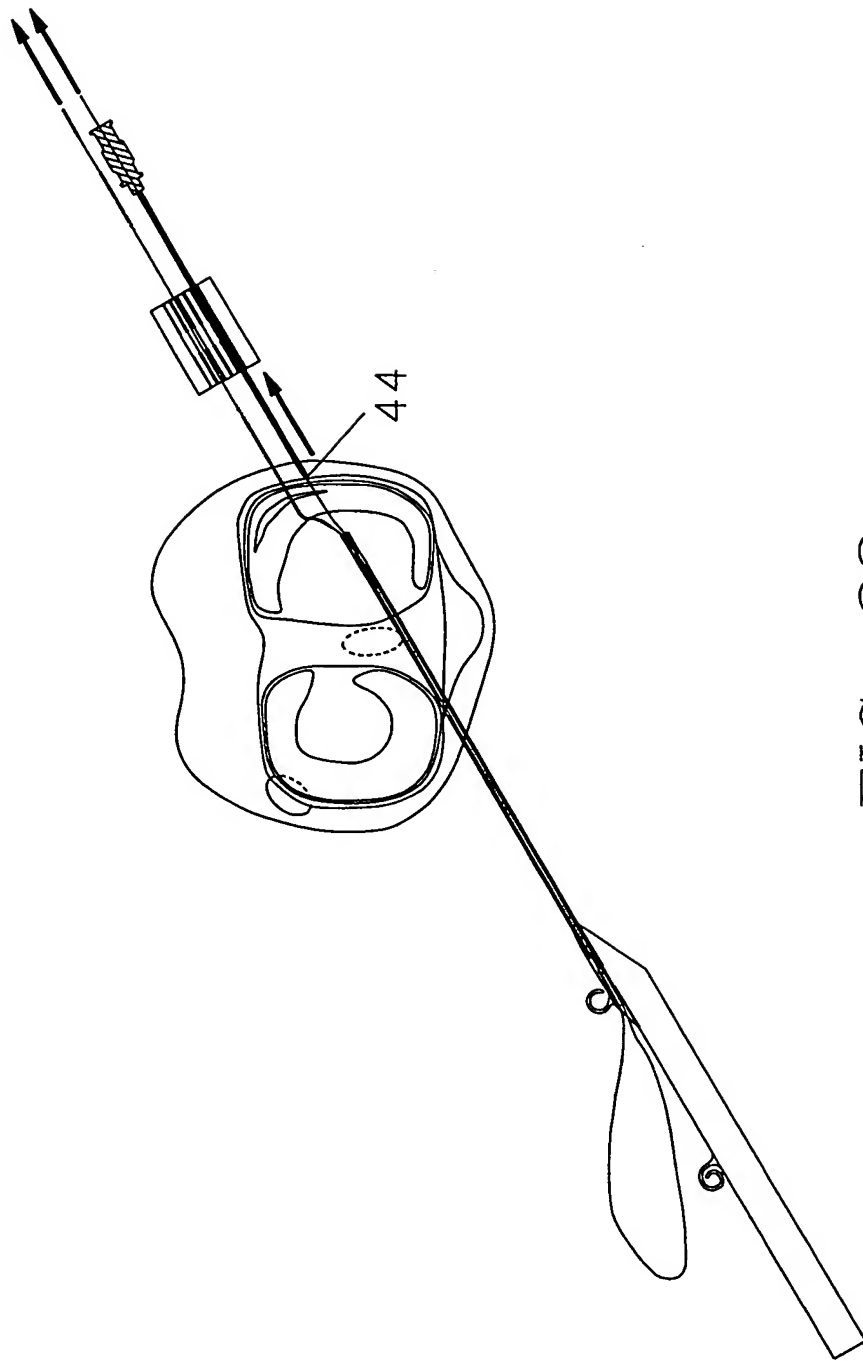

FIG. 22

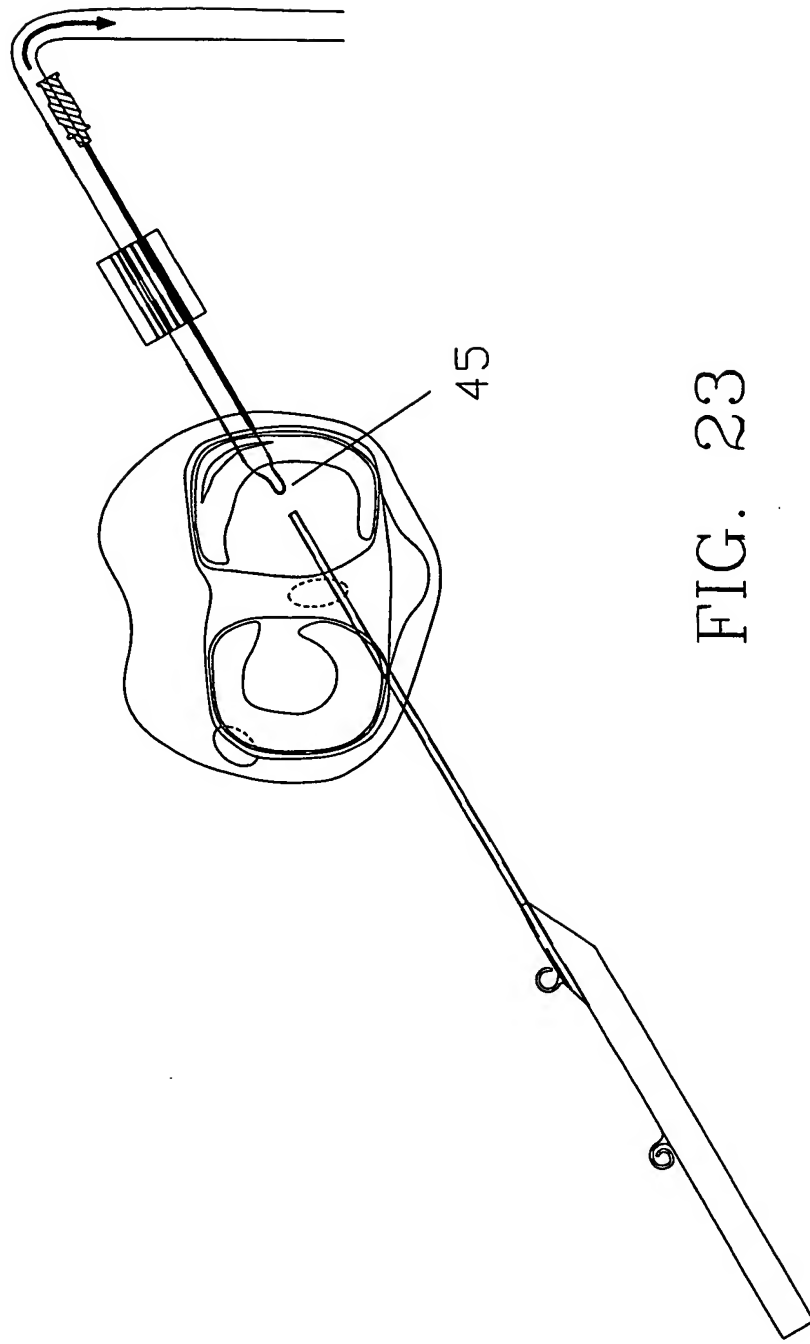

FIG. 23

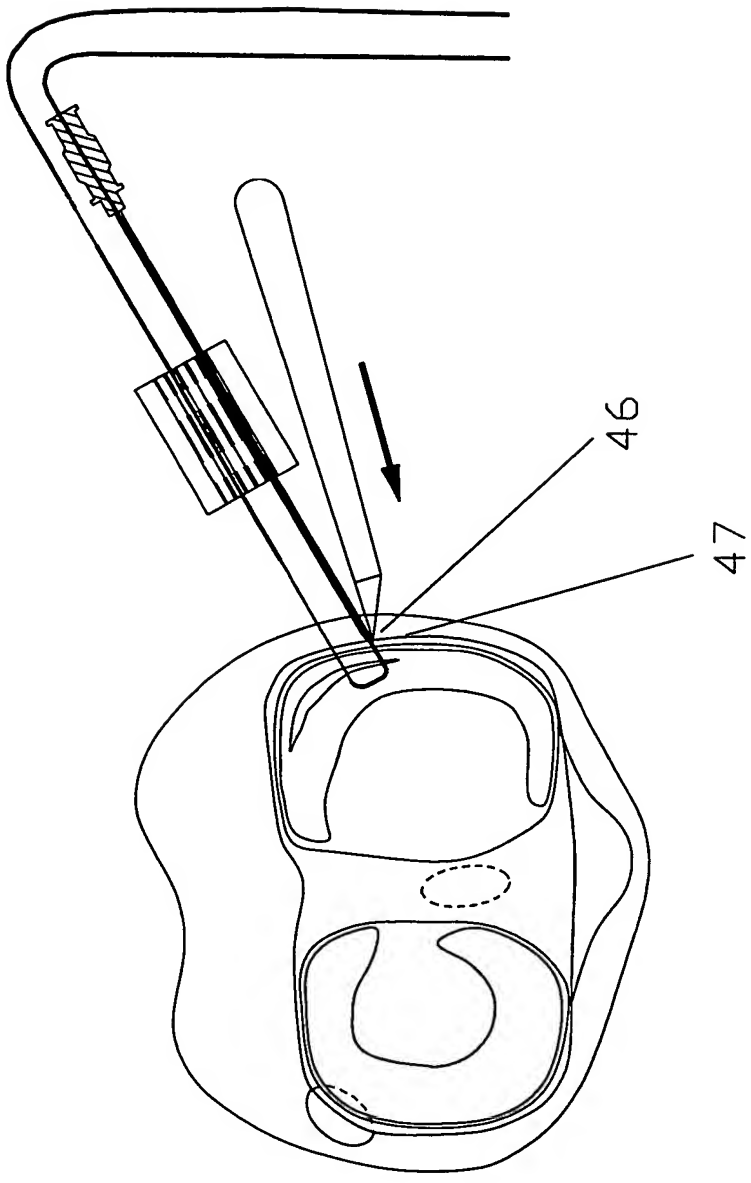

FIG. 24

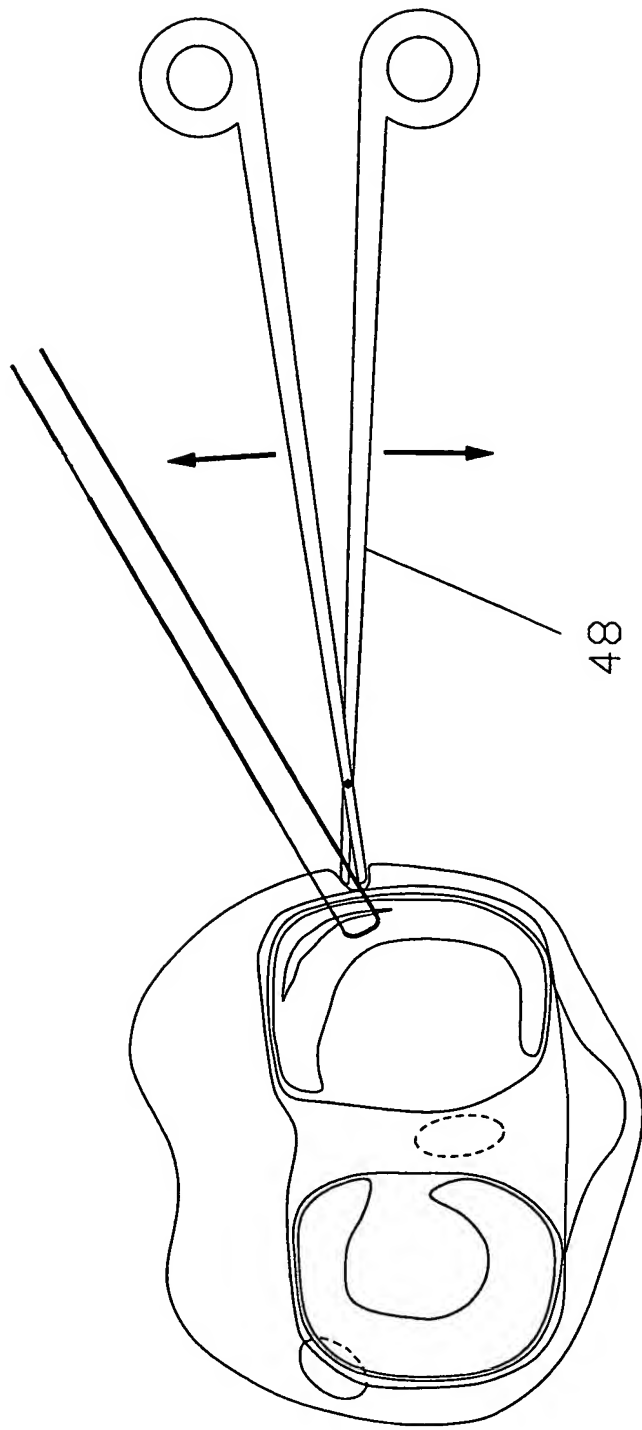

FIG. 25

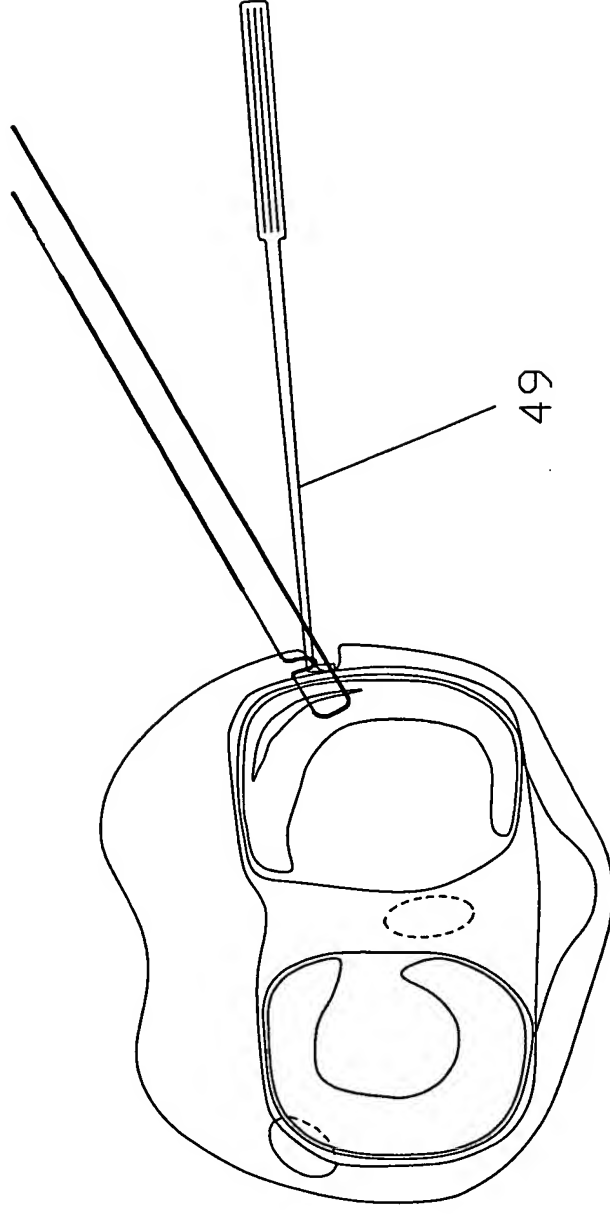

FIG. 26

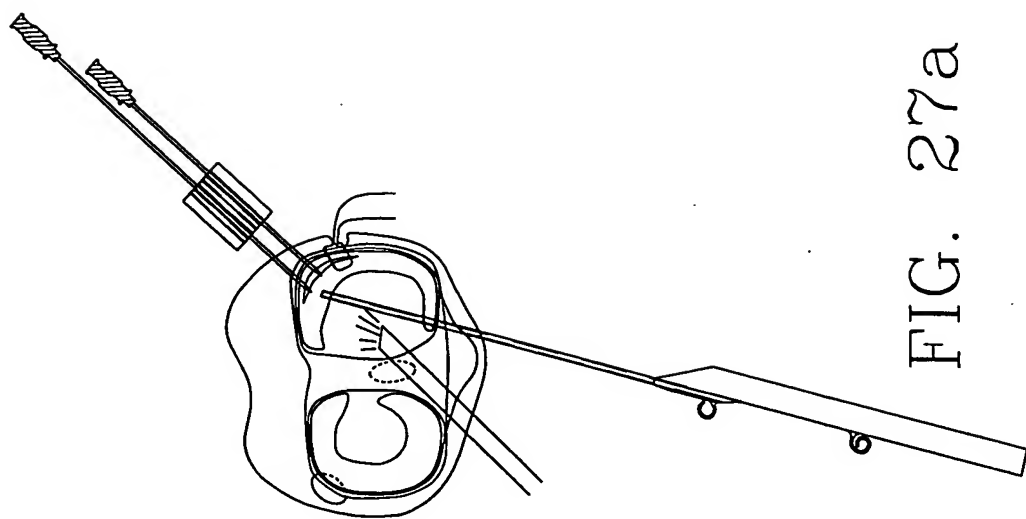

FIG. 27a

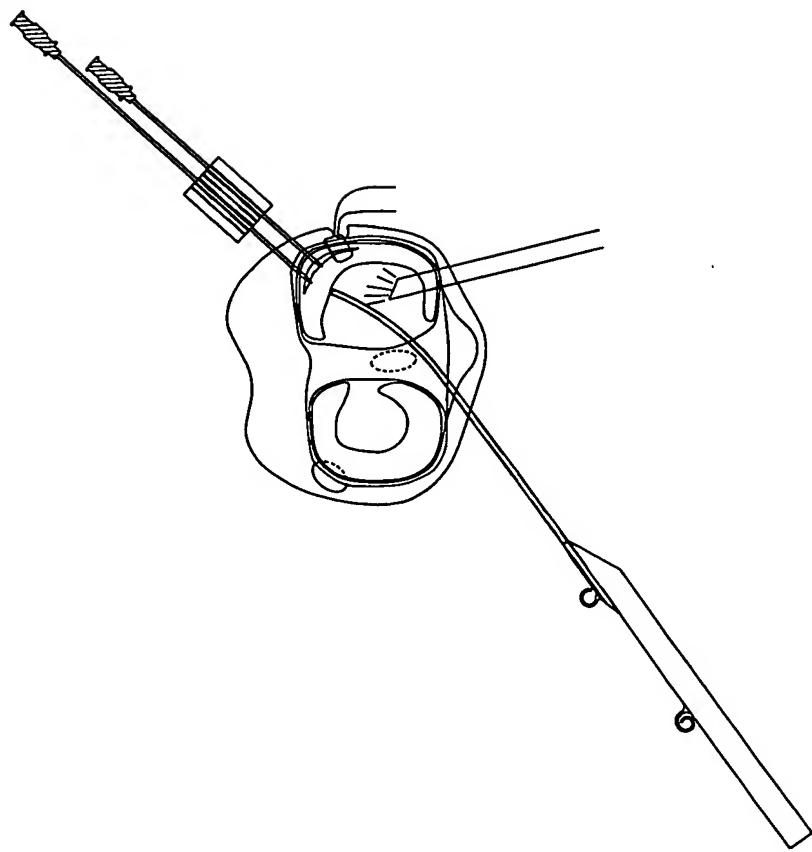

FIG. 27b

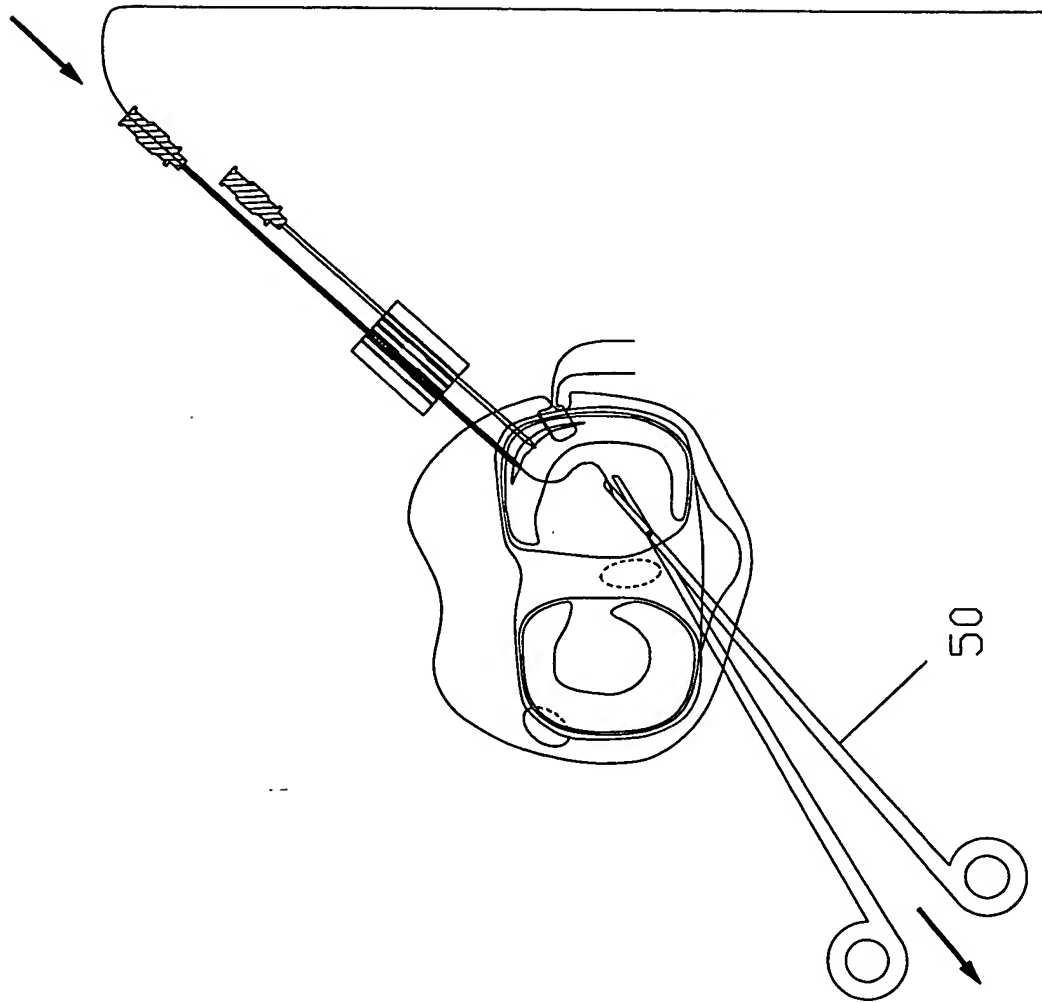

FIG. 28



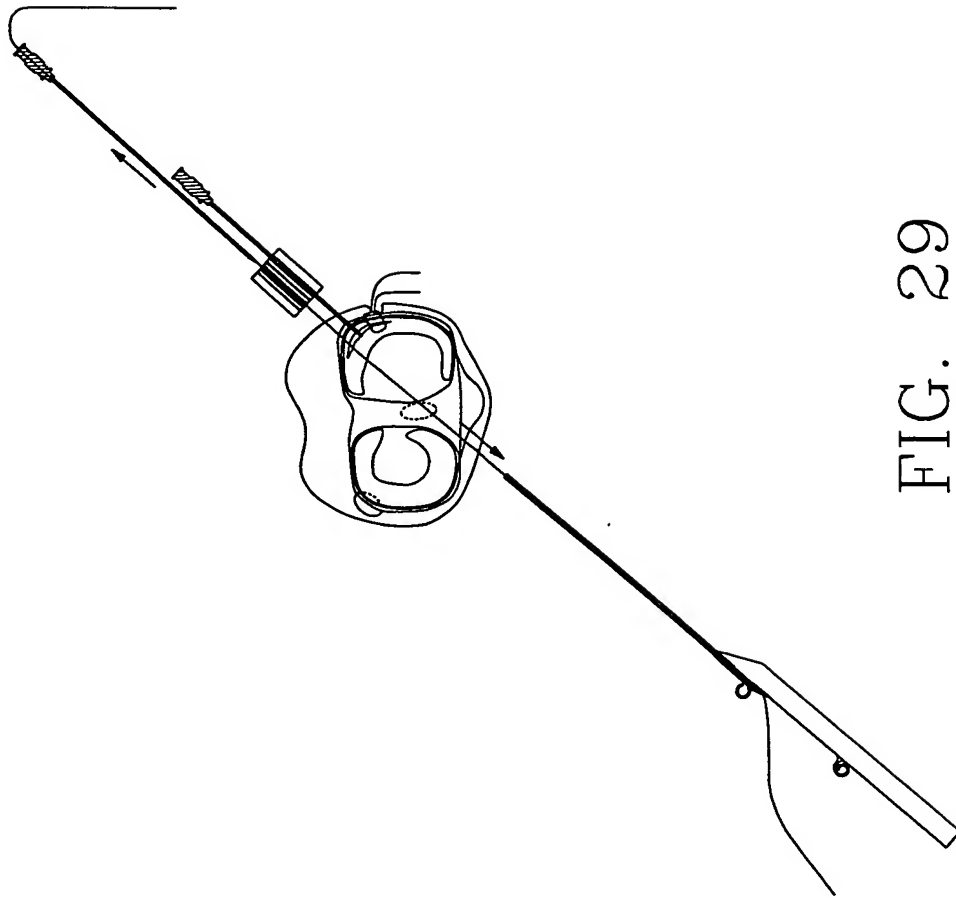

FIG. 29

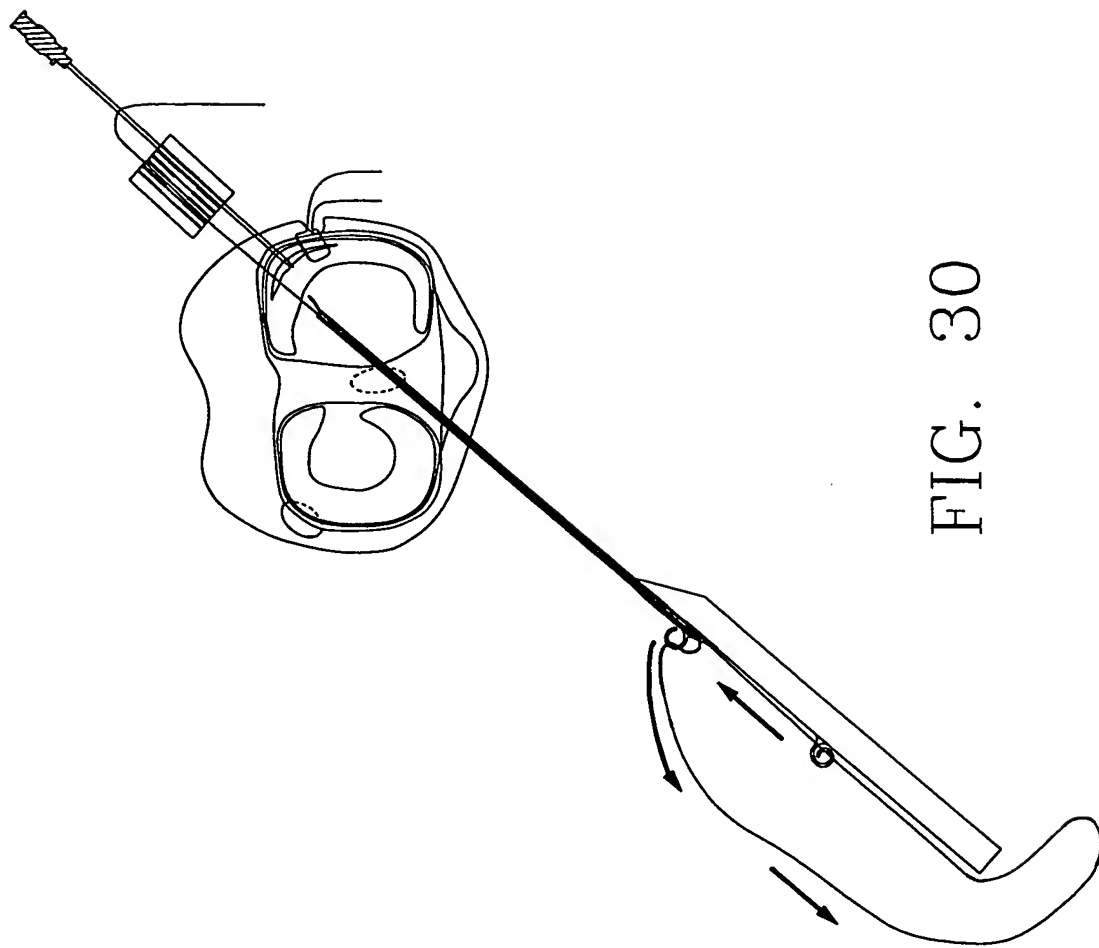

FIG. 30

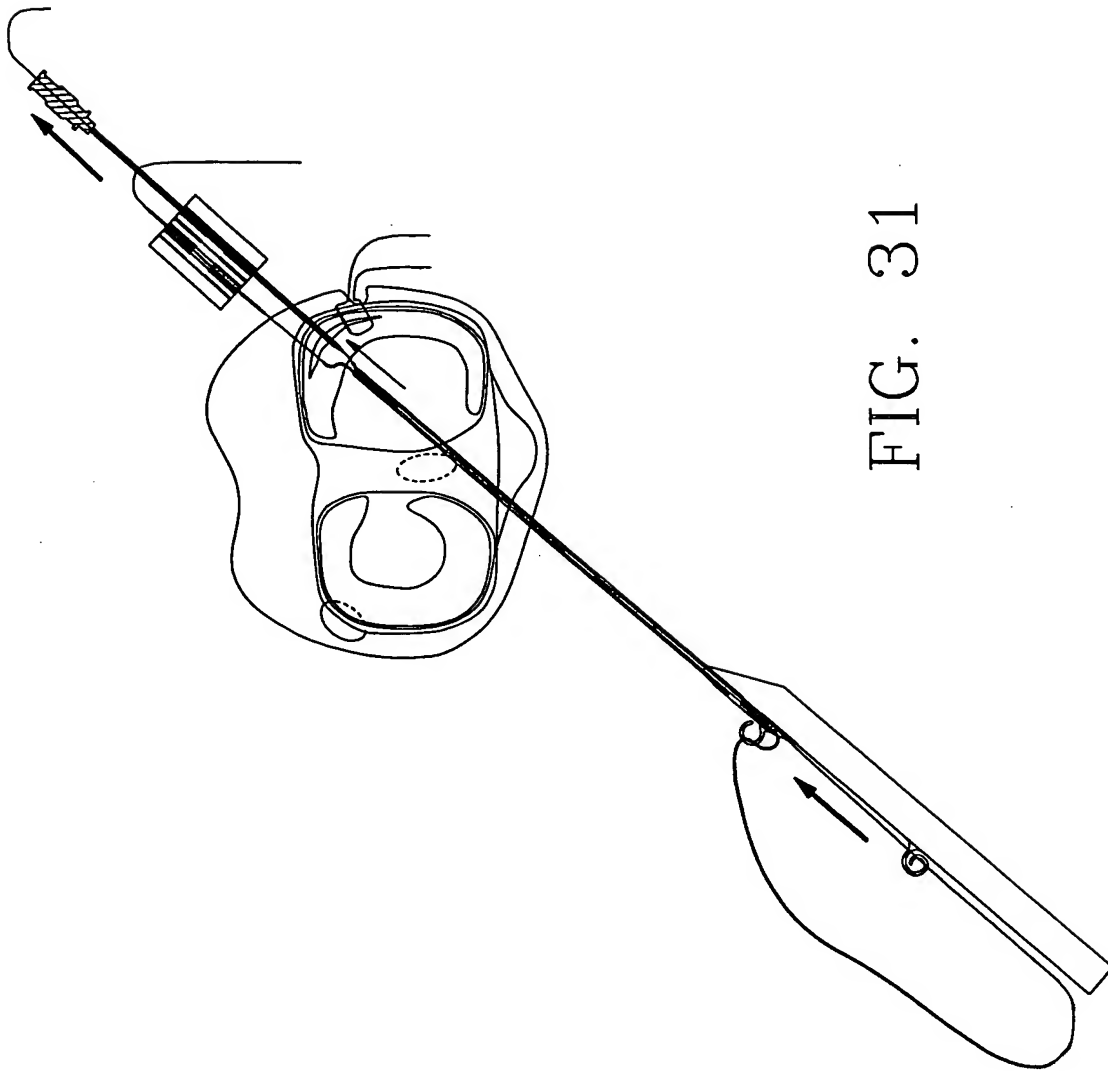

FIG. 31

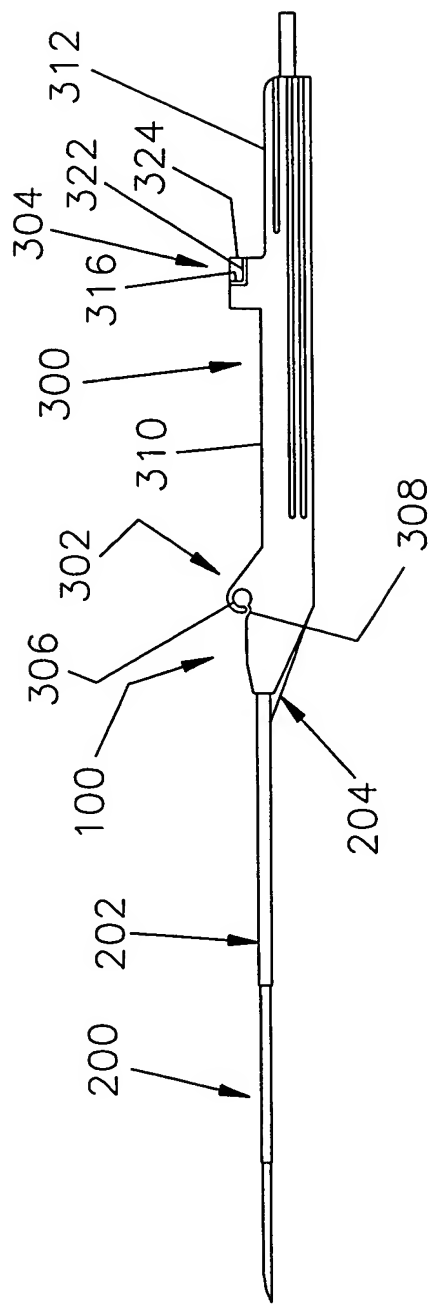

FIG. 32

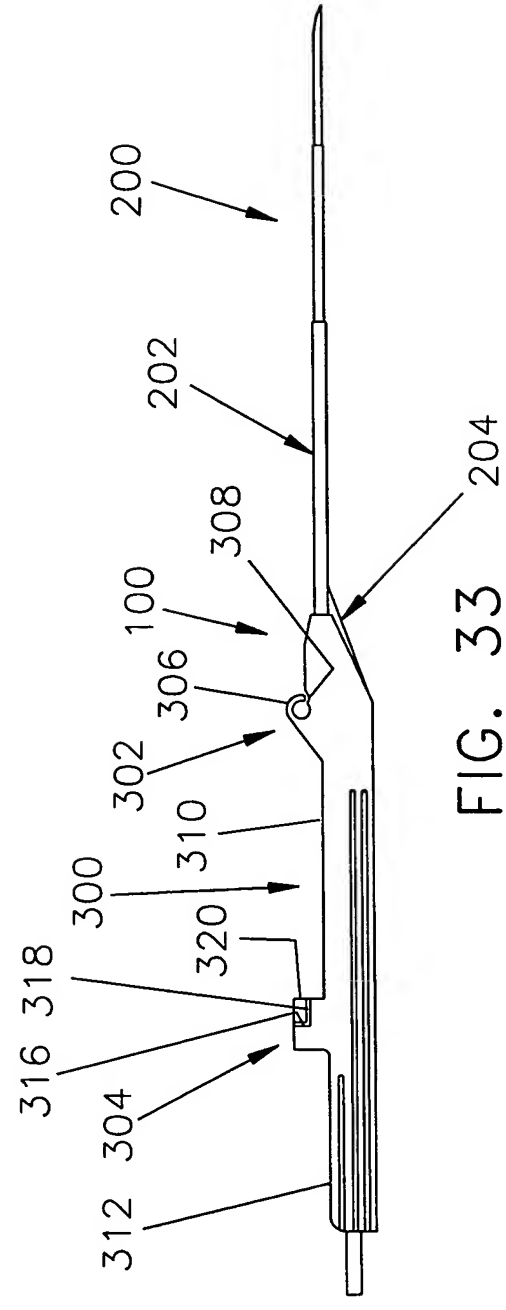

FIG. 33

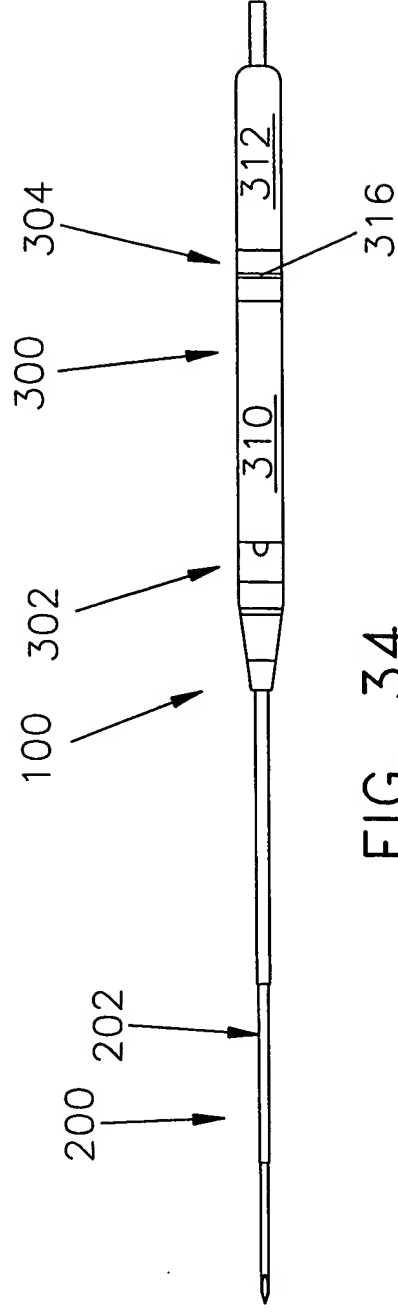

FIG. 34

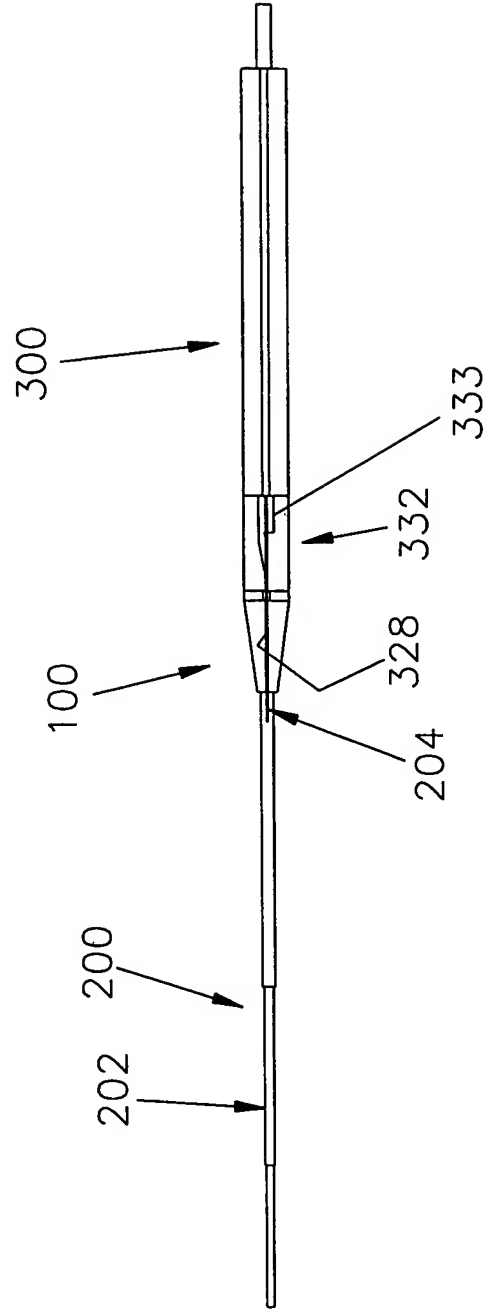

FIG. 35



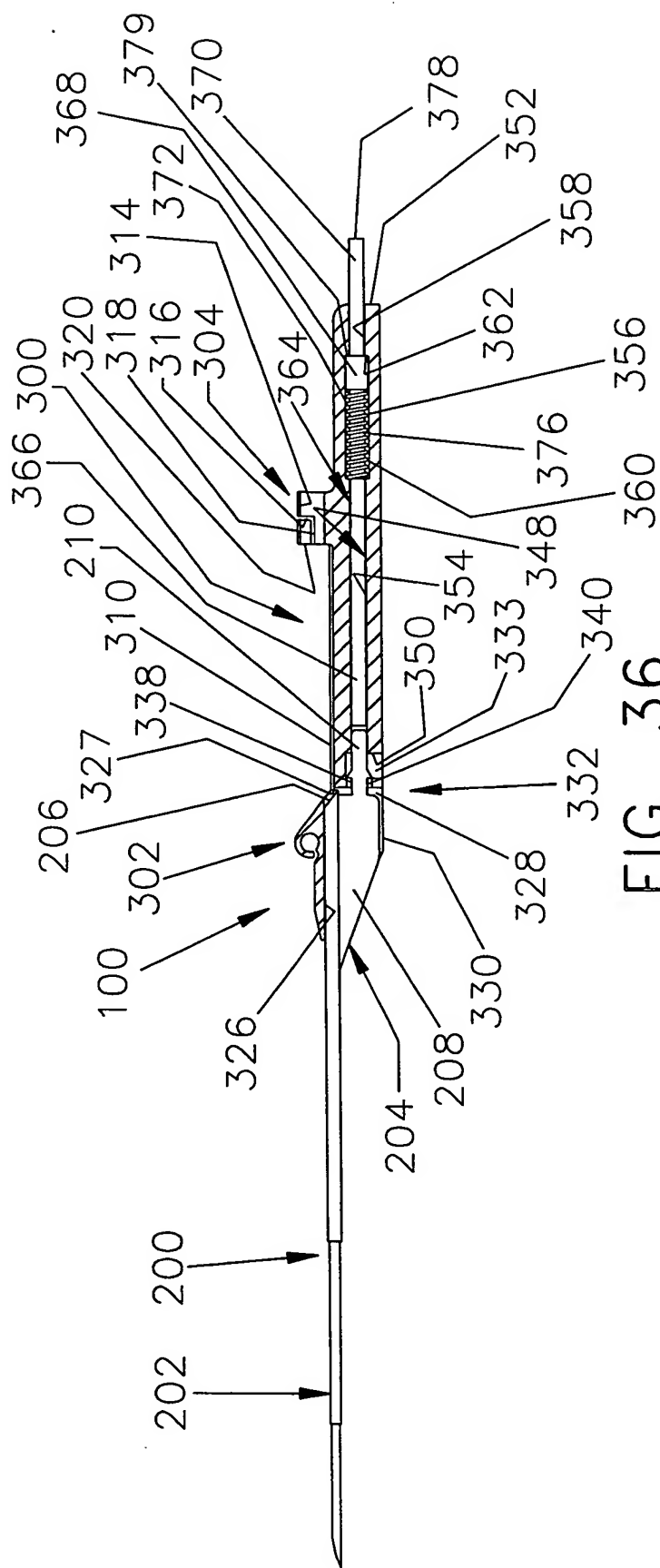

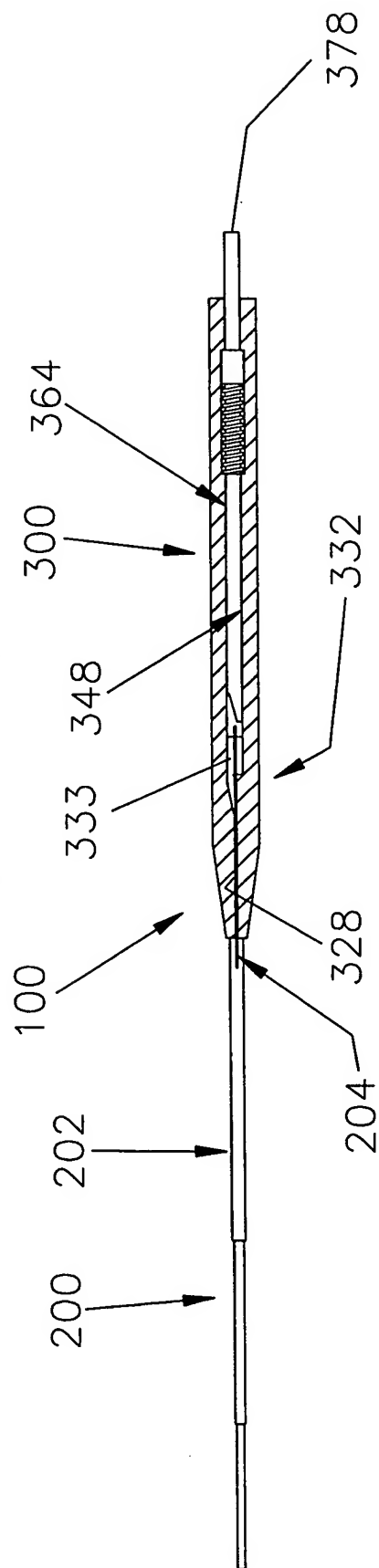

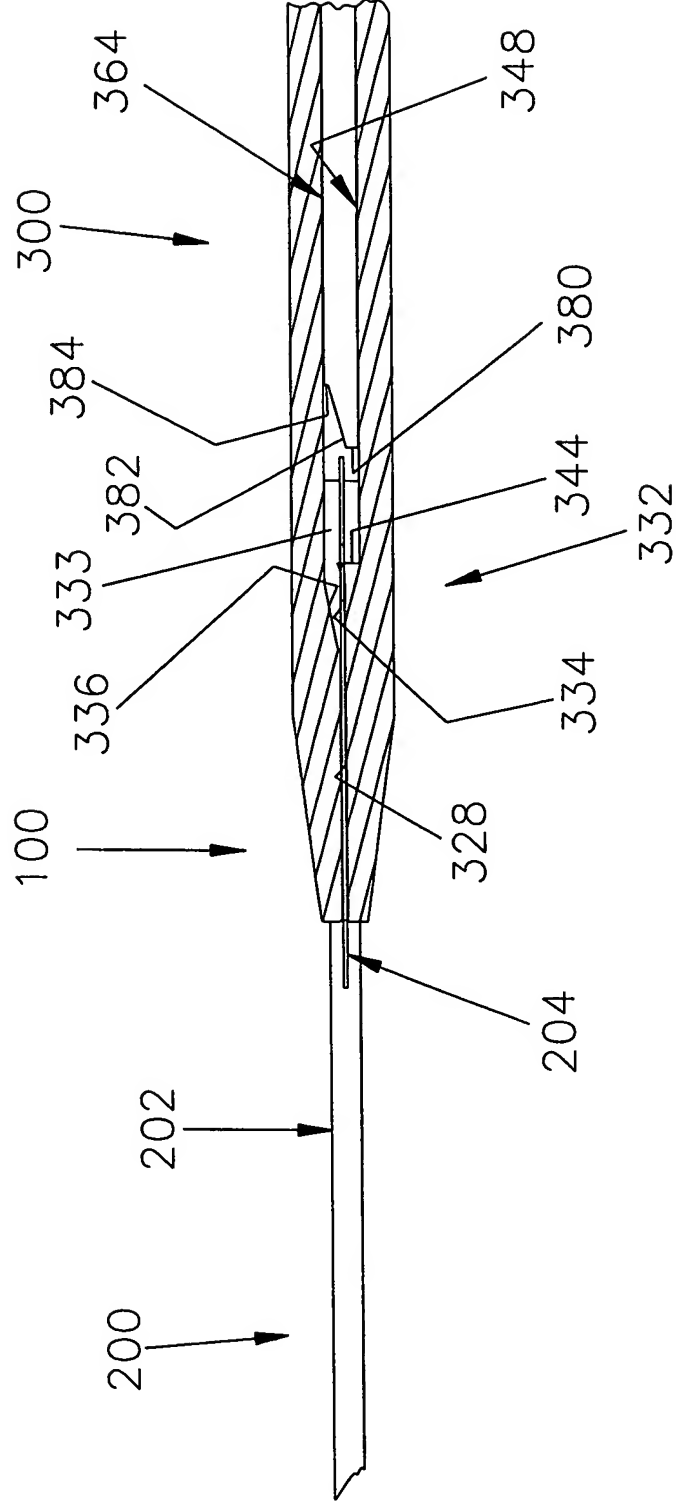

FIG. 37A





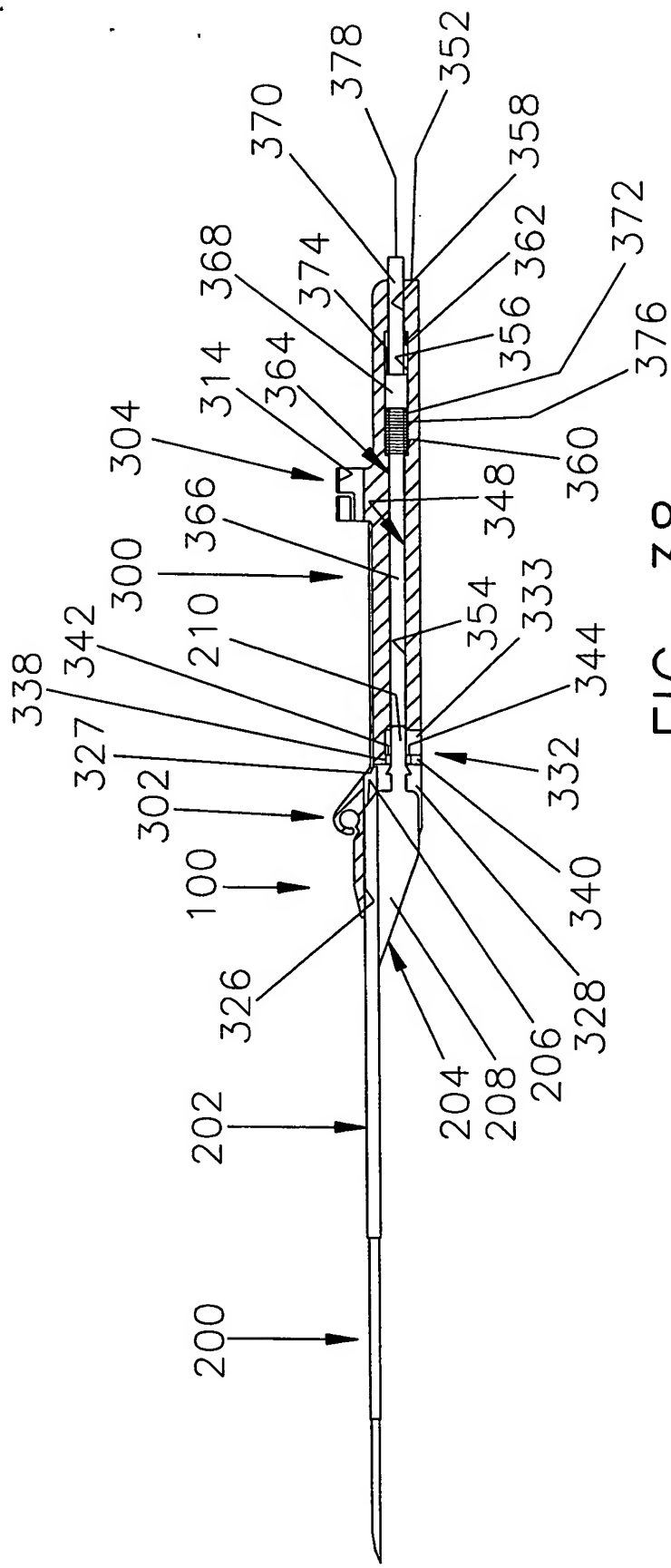

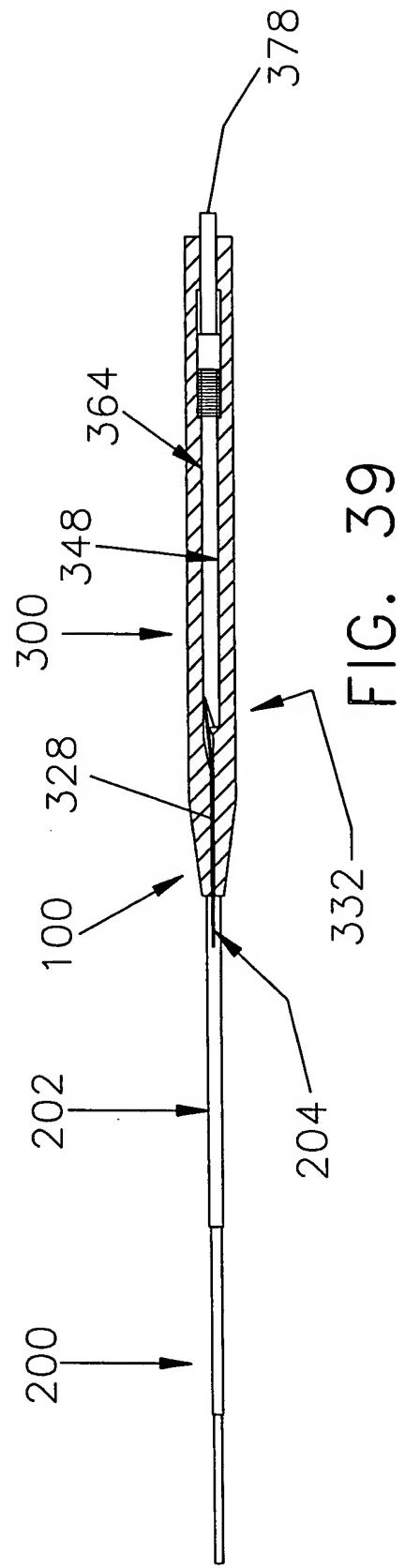

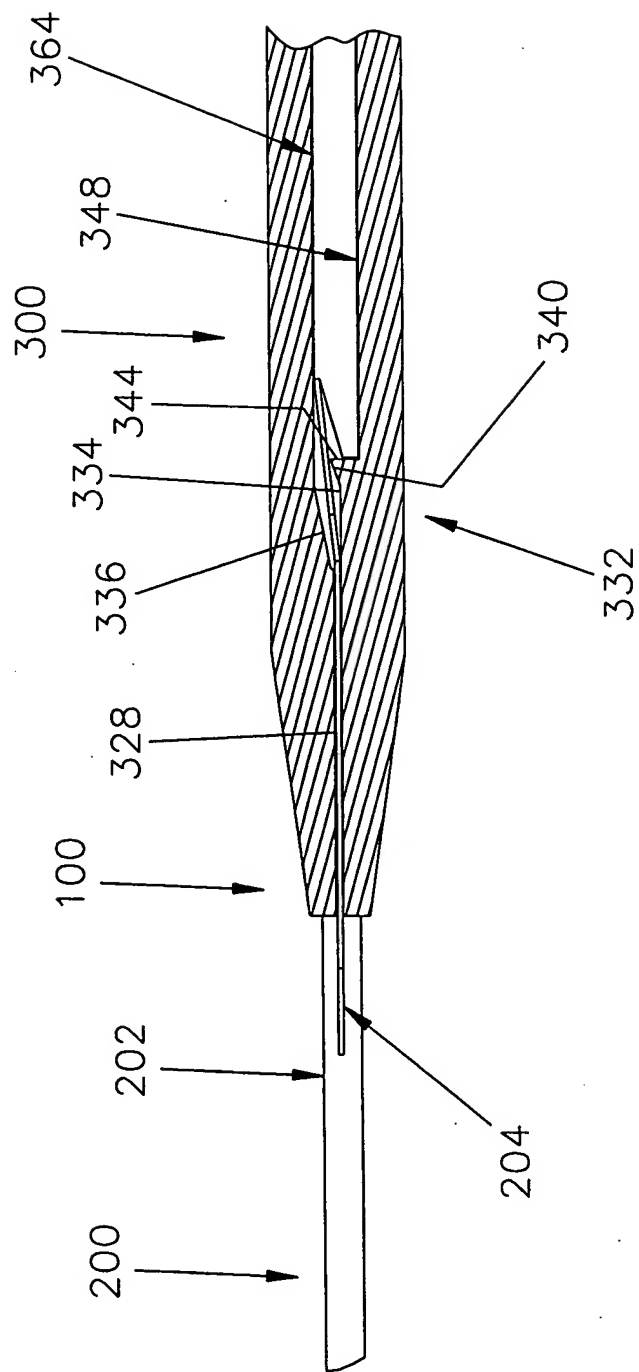

FIG. 39A

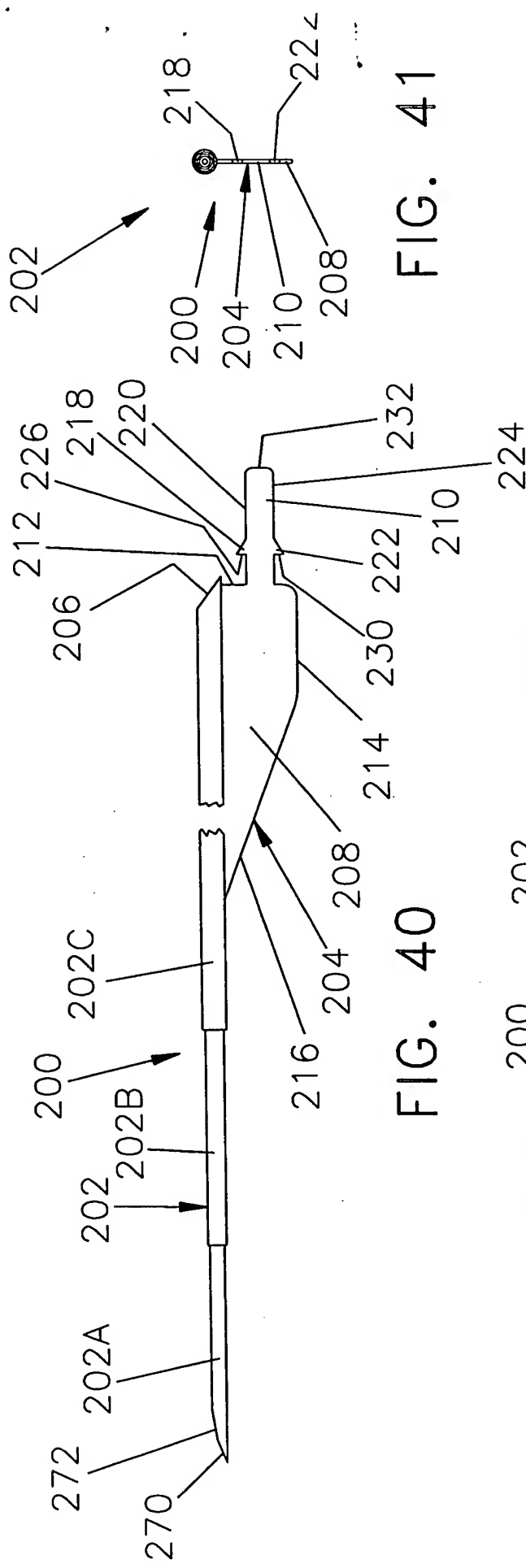

FIG. 40

FIG. 41

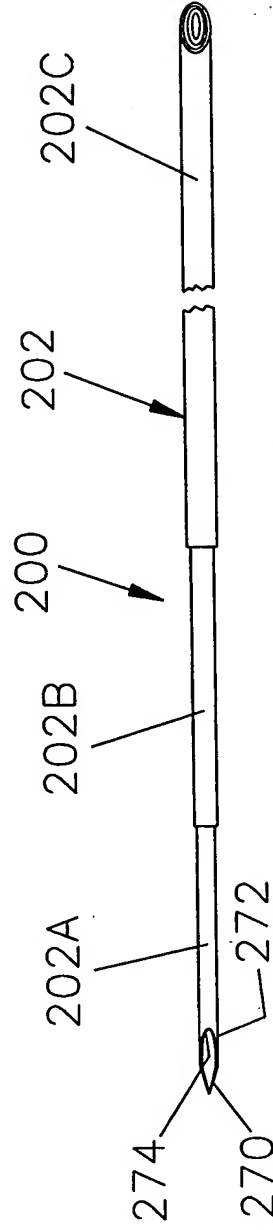

FIG. 42

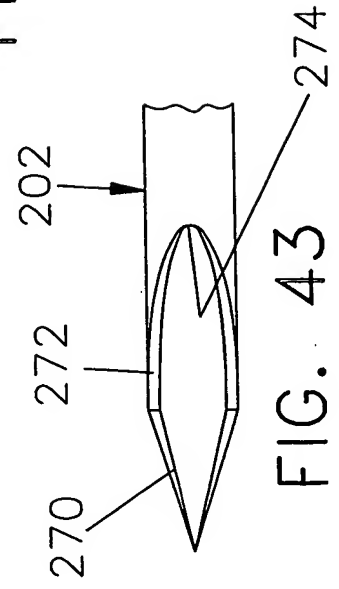

FIG. 43

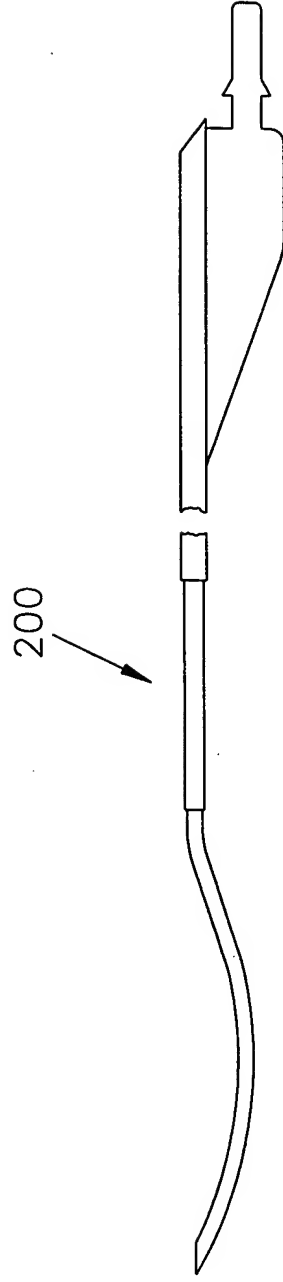

FIG. 44

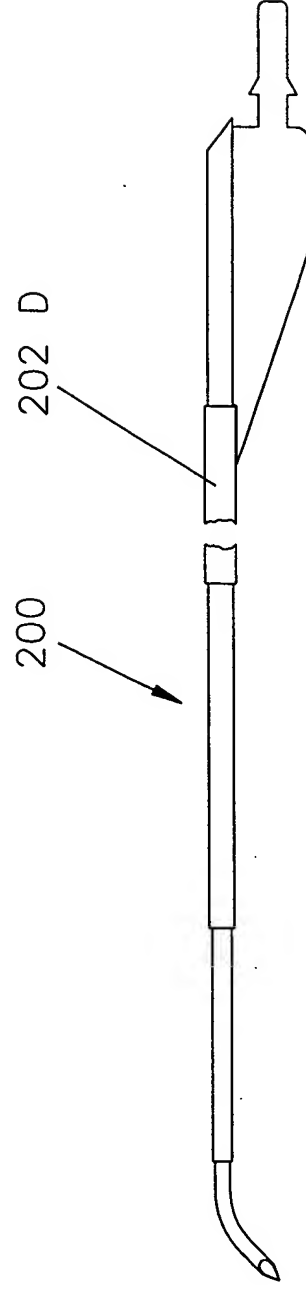

FIG. 45

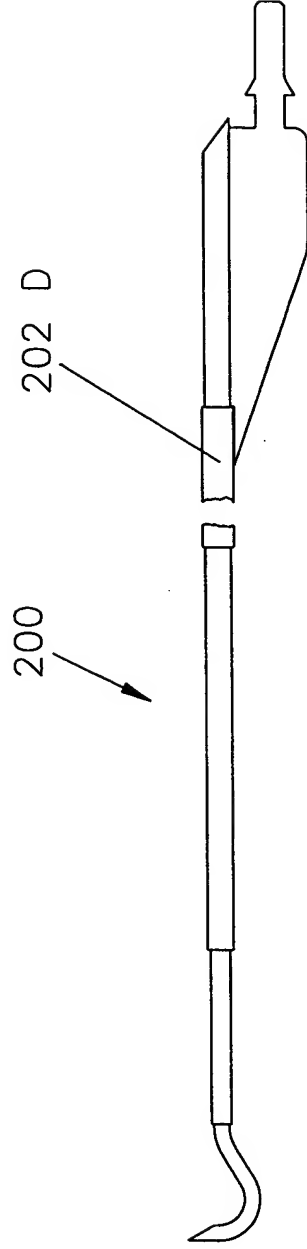

FIG. 46

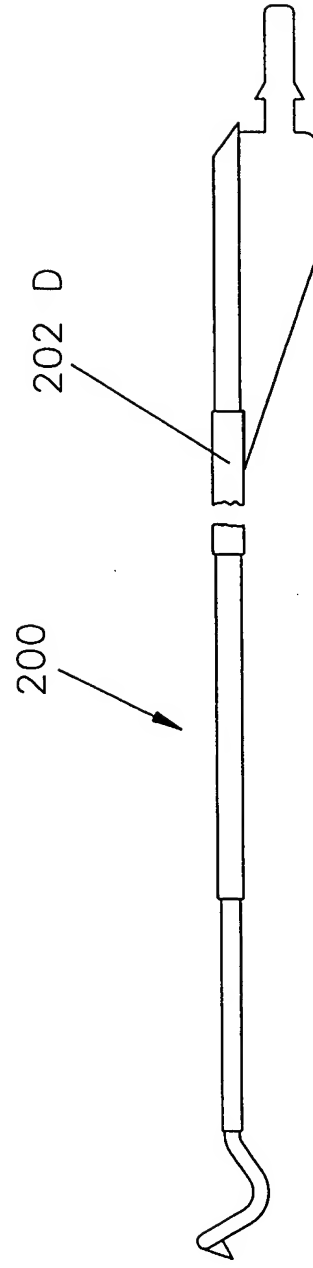

FIG. 47

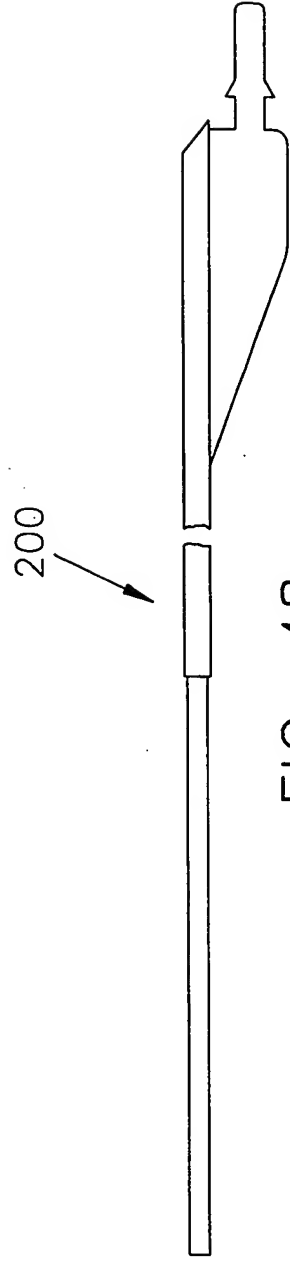

FIG. 48

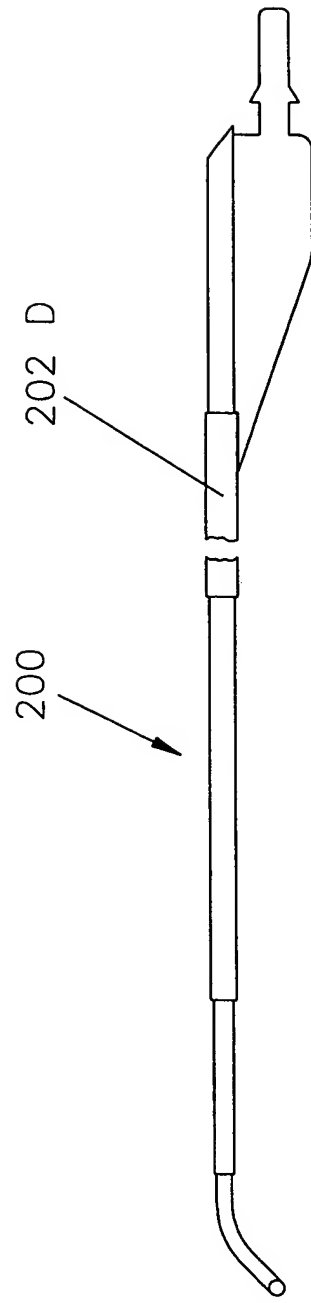

FIG. 49

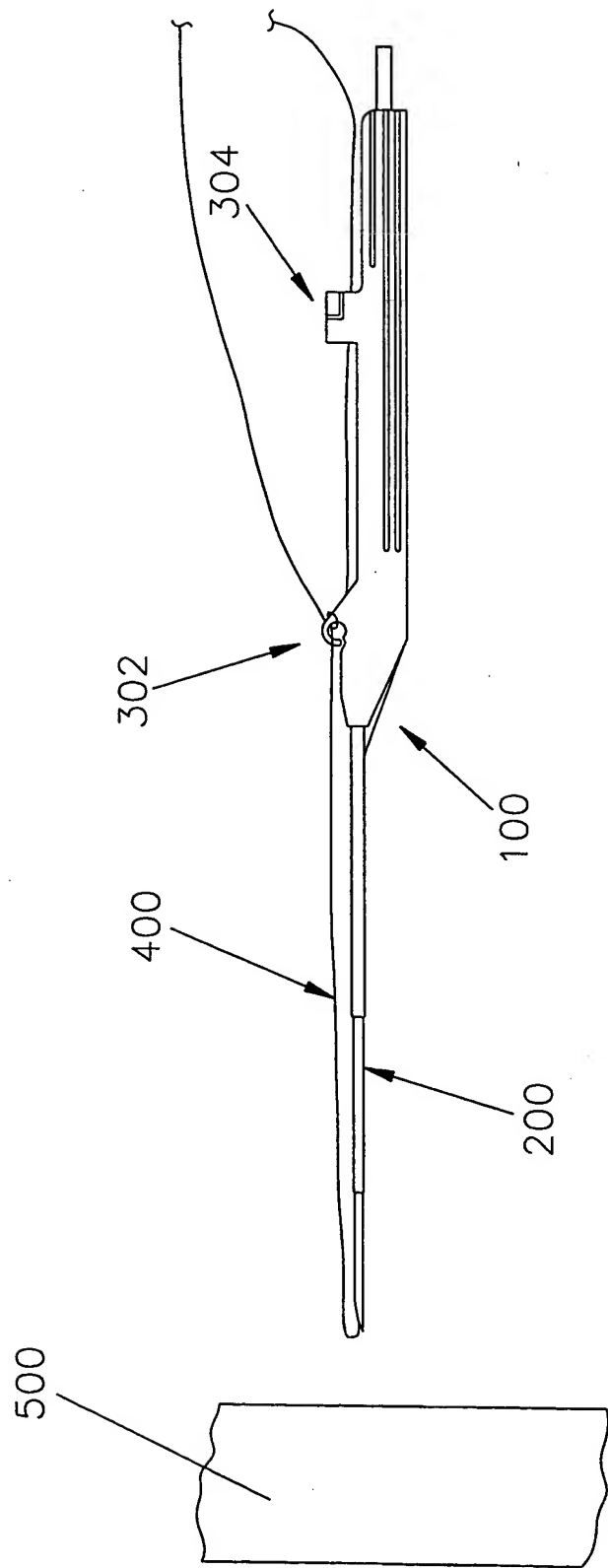

FIG. 50

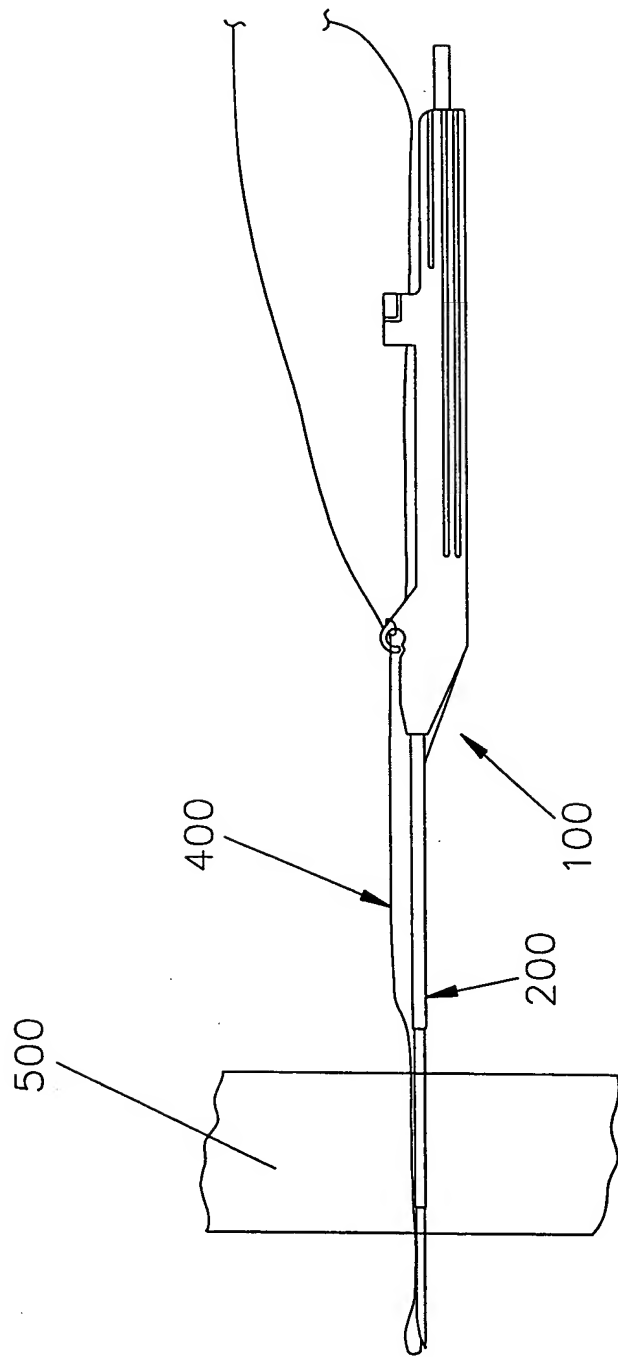

FIG. 51

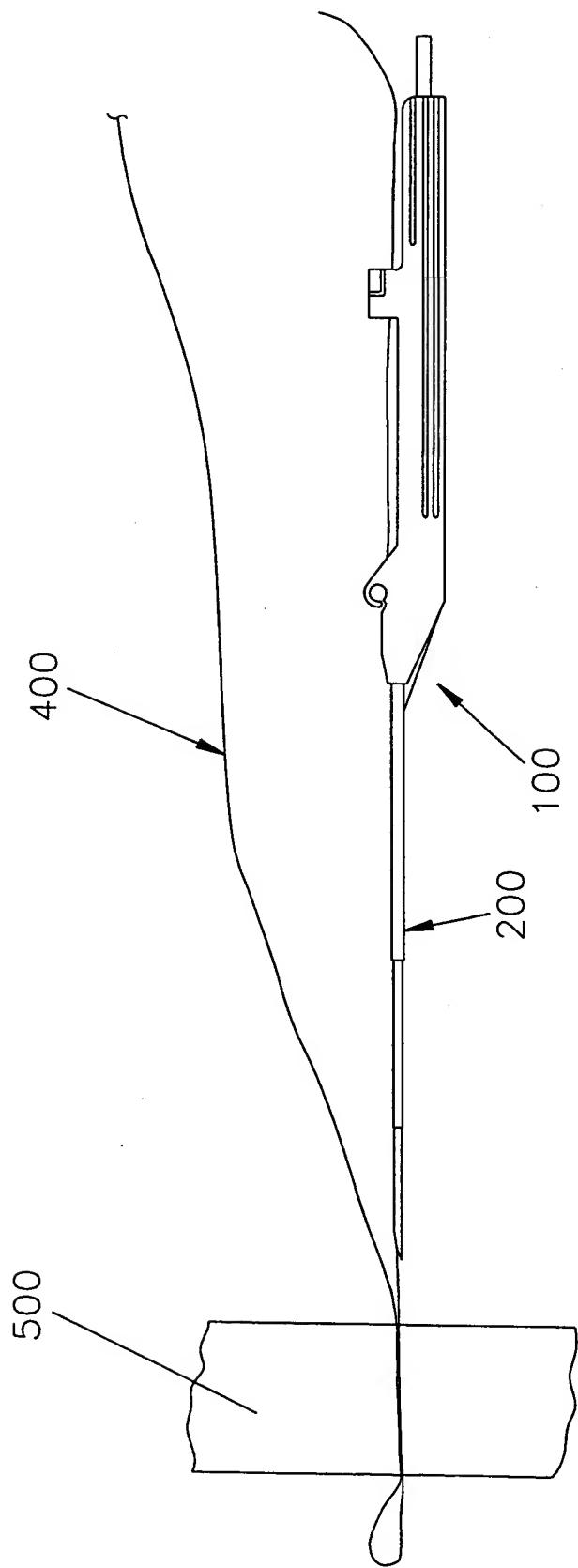

FIG. 52



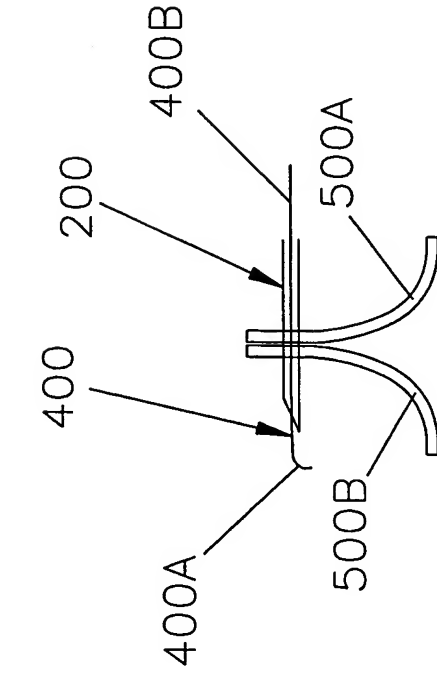

FIG. 53

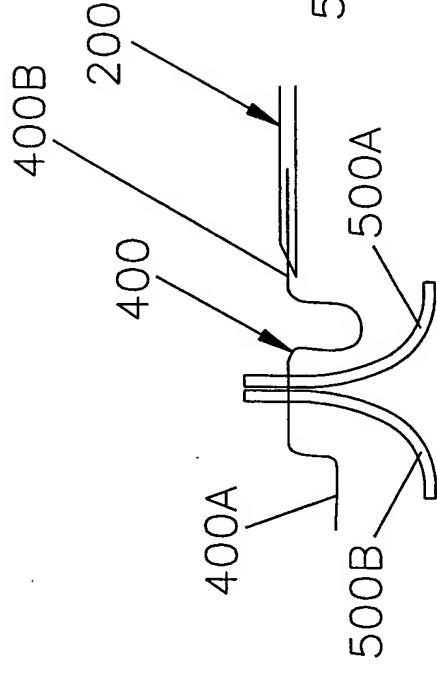

FIG. 54

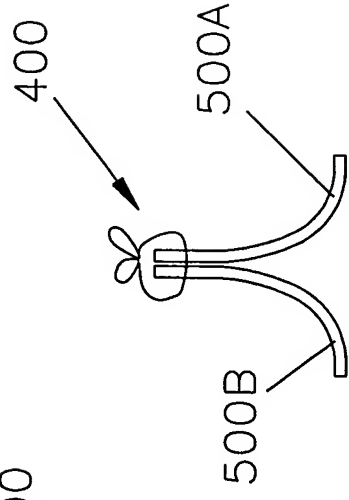

FIG. 55

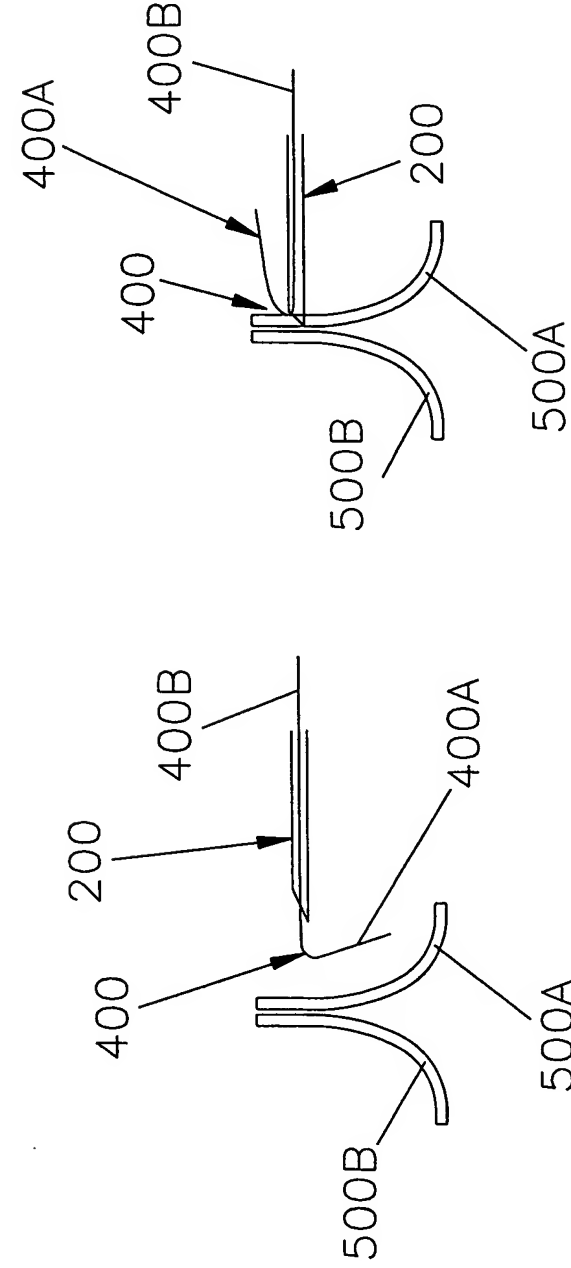

FIG. 56

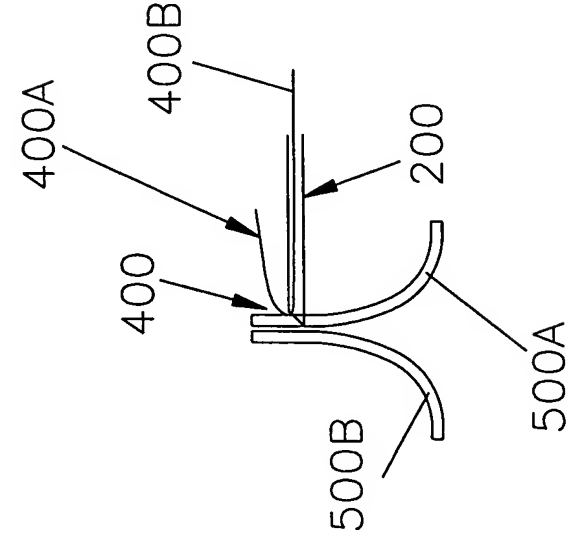

FIG. 57

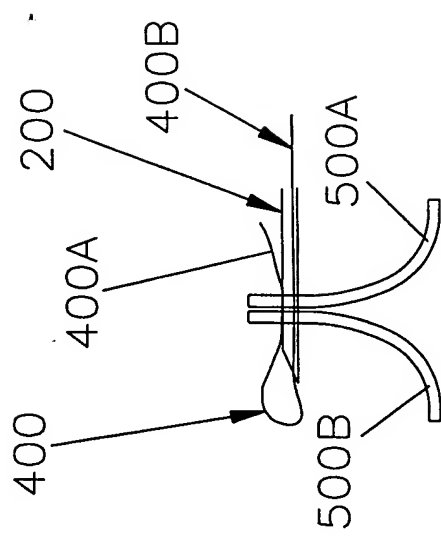

FIG. 58

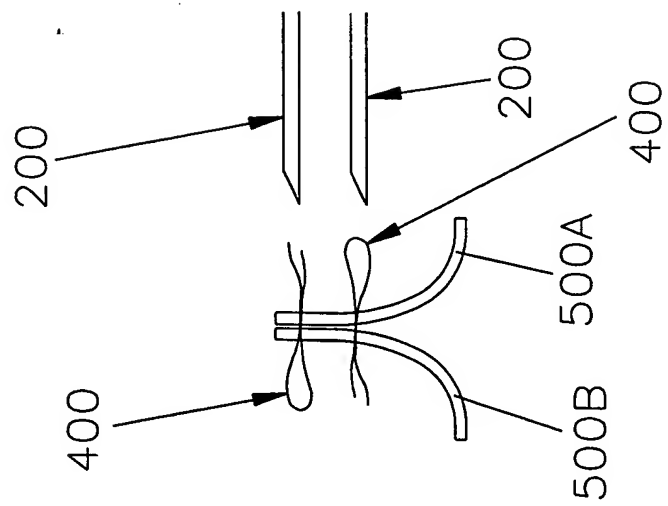

FIG. 61

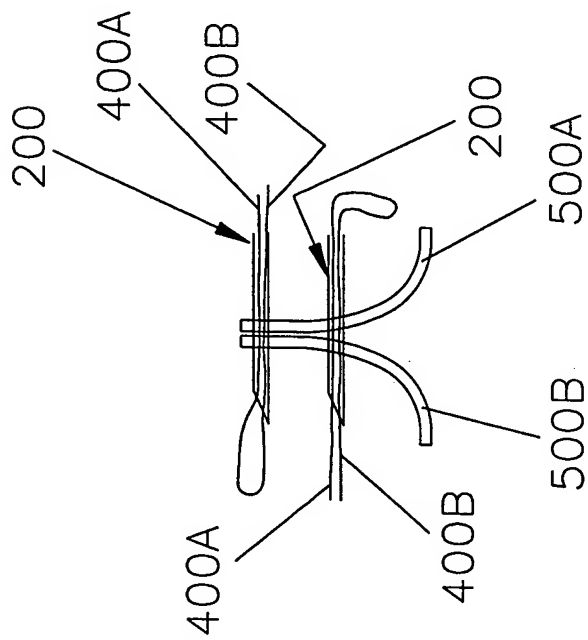

FIG. 60

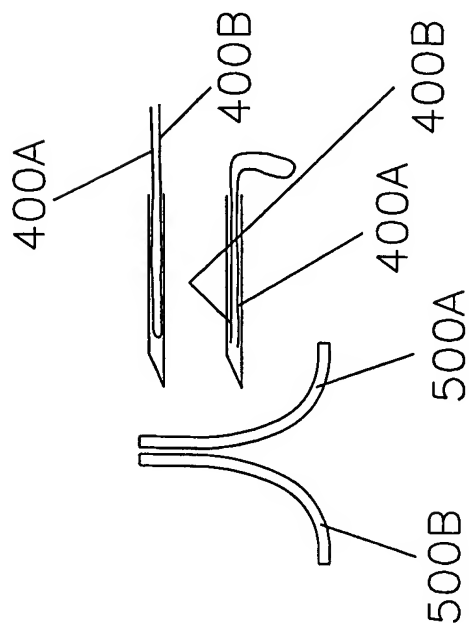

FIG. 59

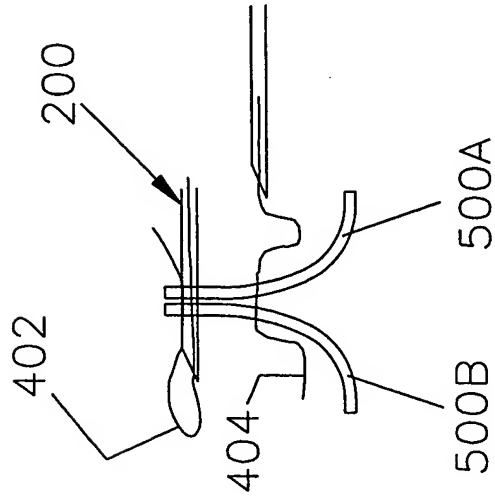

FIG. 62

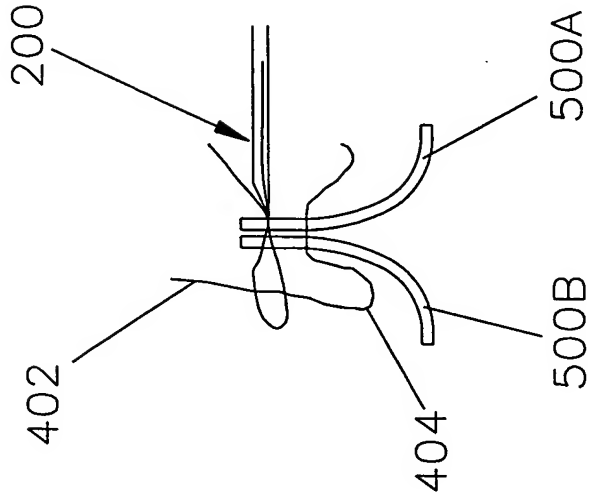

FIG. 63

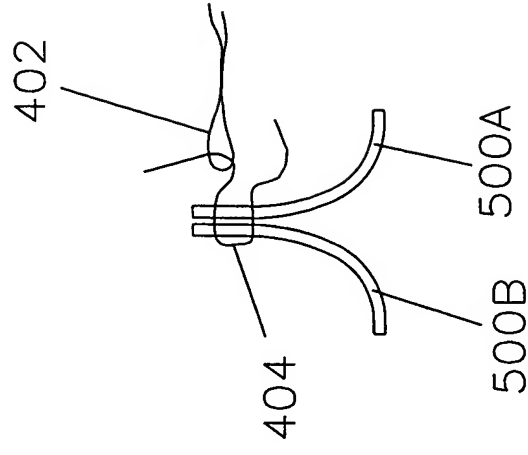

FIG. 64

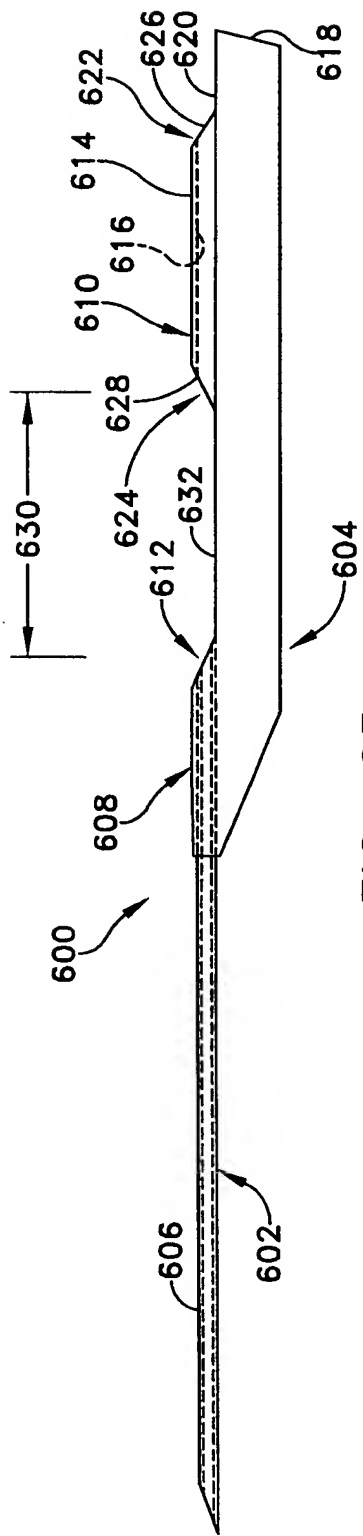

FIG. 65

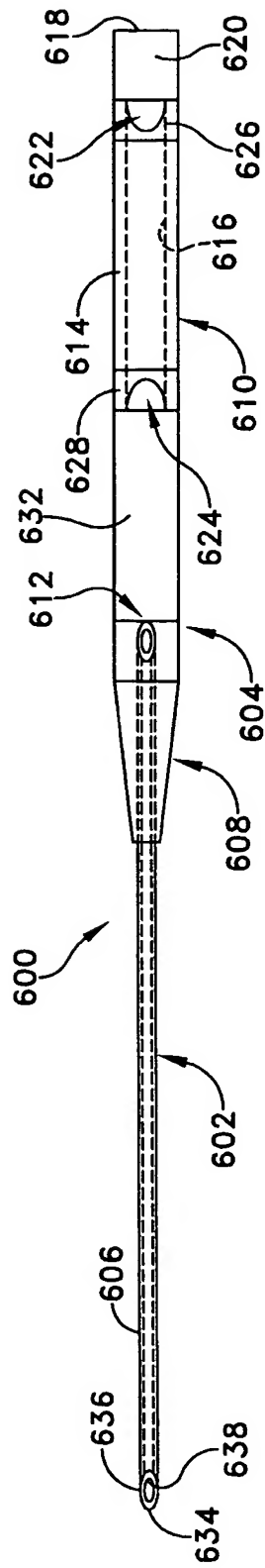

FIG. 66

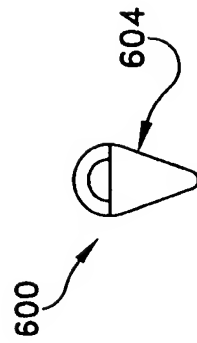

FIG. 67



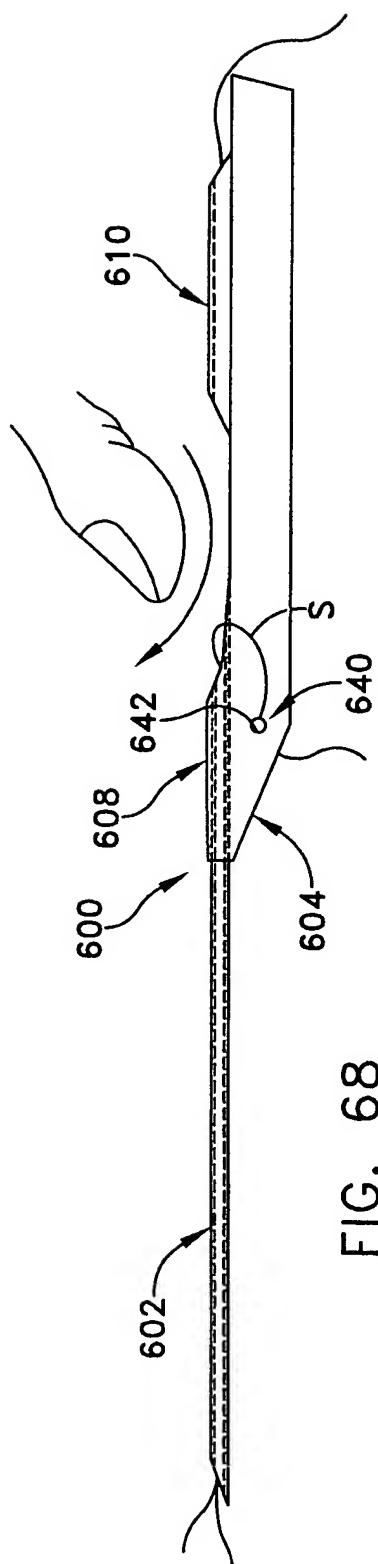

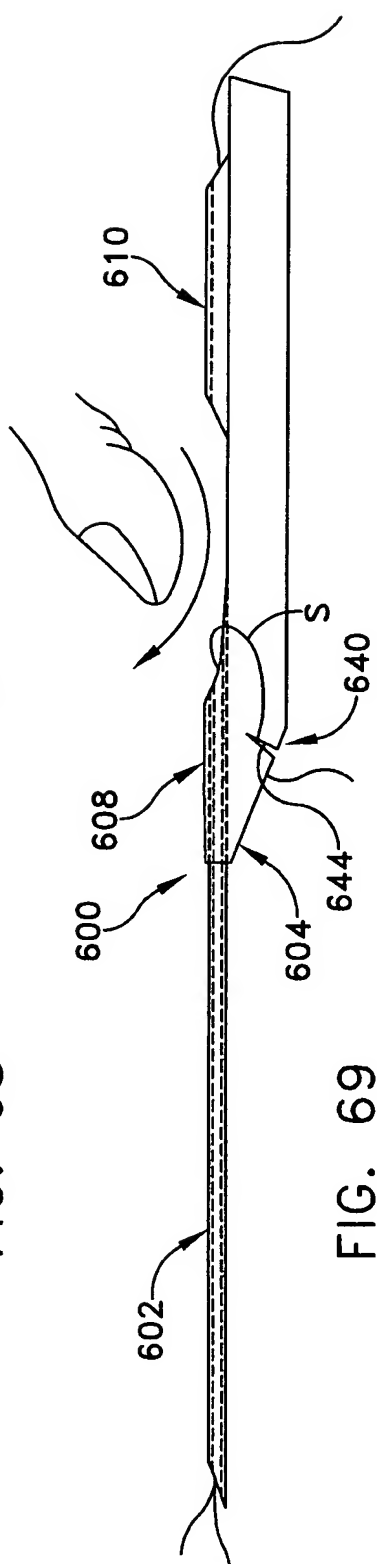

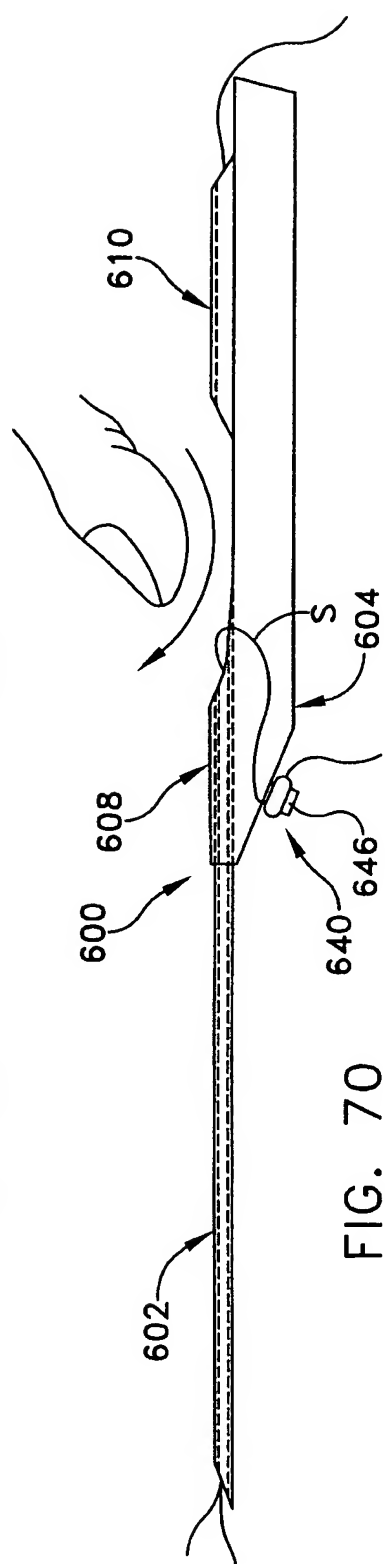

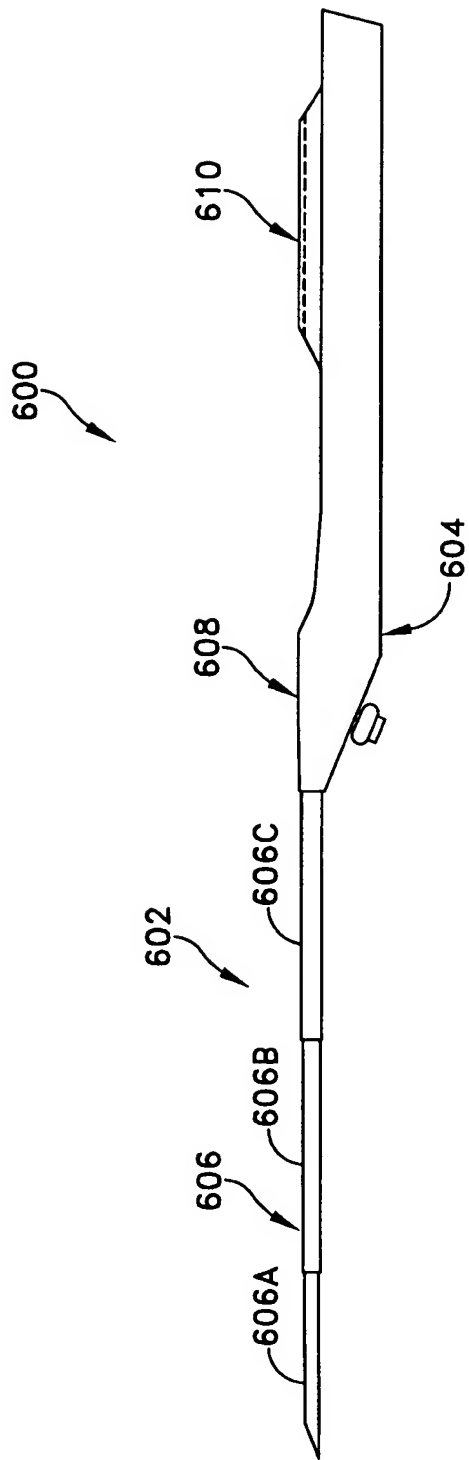

FIG. 71

FIG. 73

FIG. 72

FIG. 76

FIG. 77



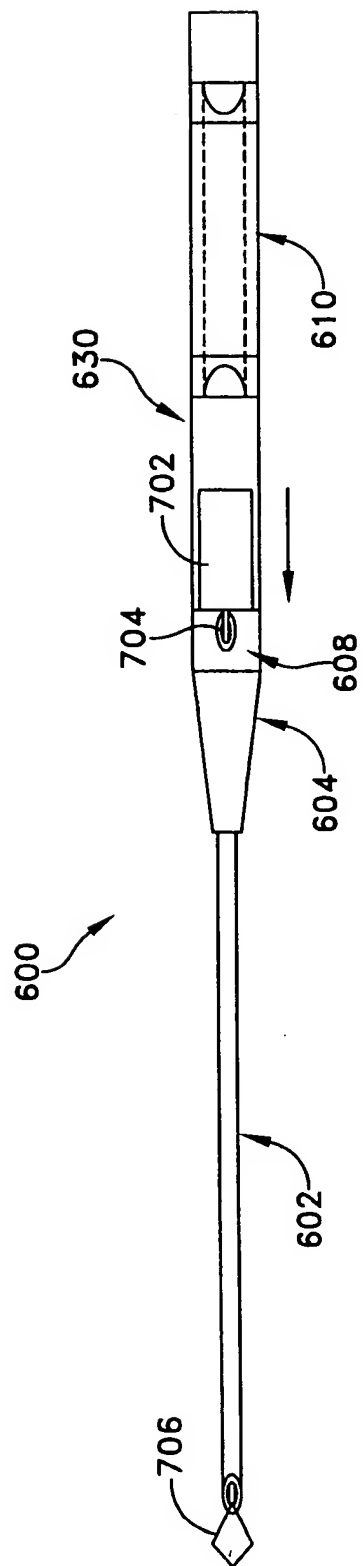

FIG. 75

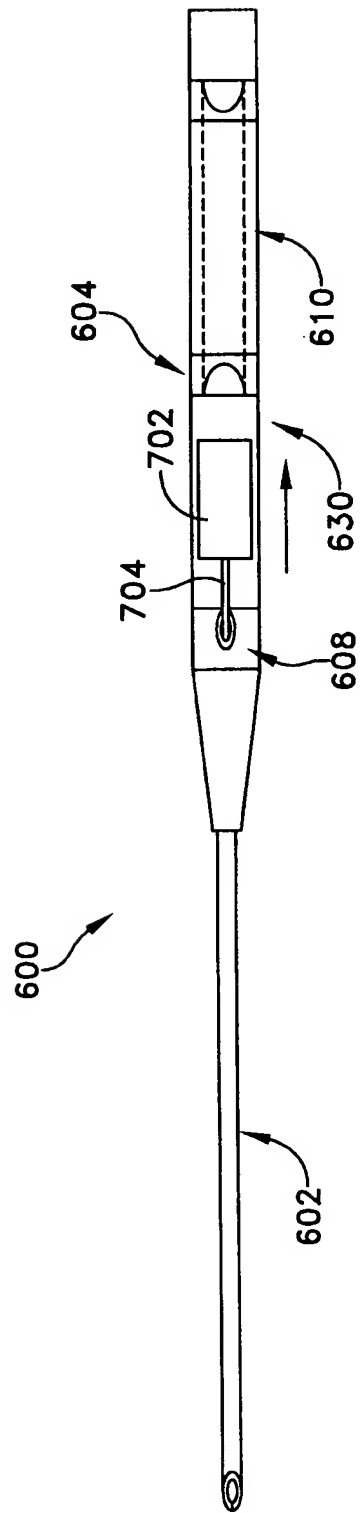

FIG. 74

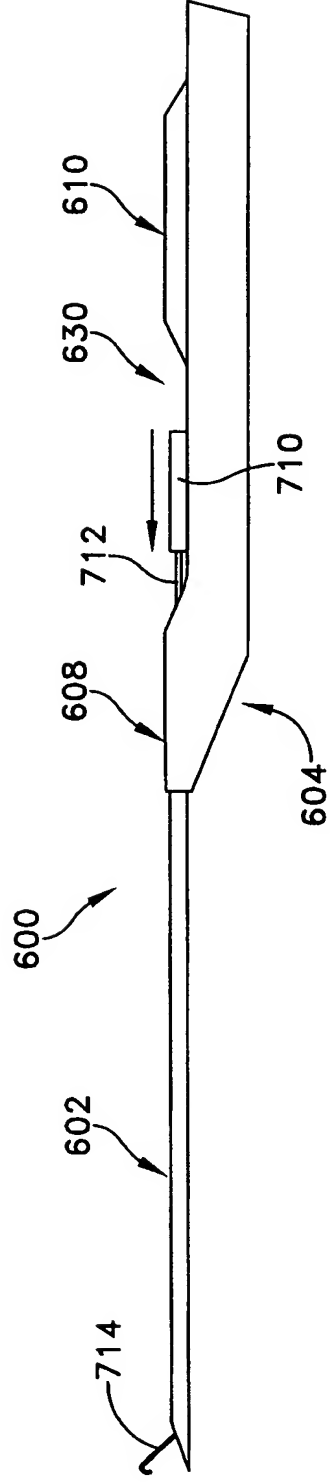

FIG. 79

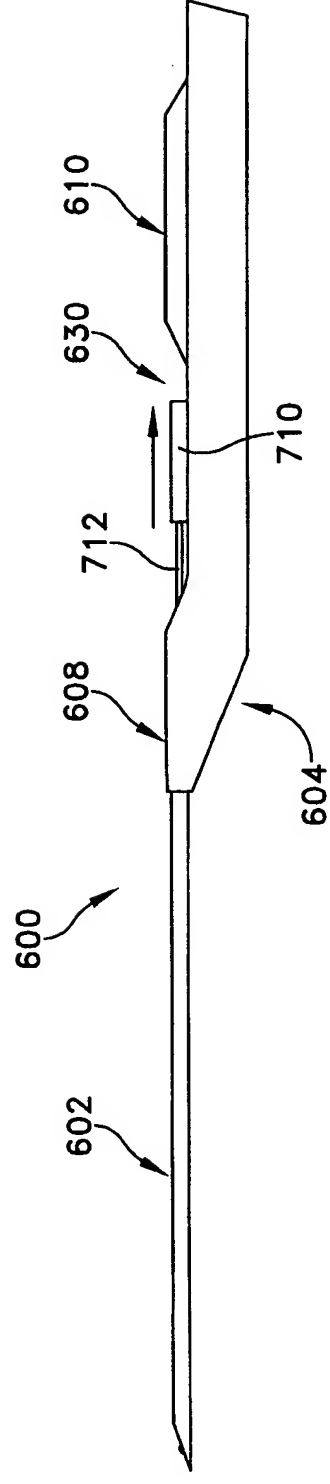

FIG. 78

